

TAVI Zirvesi

TAVI Kardiyak Komplikasyon

Dr. Sabri Demircan
İstanbul Bilim Üniversitesi
Kardiyoloji Anabilim Dalı



Olgu

- 82 y, K
- Efor dispnesi
- Özgeçmiş: 2002 AF ablasyonu (Permanent AF),
Kapak hastalığı
- Fizik muayene: AC bazellerde raller, sistolik üfürüm
ve 1+ ödem

Olgu

EKO

- Sistolik fonksiyonlar normal
- AKA 0,7 cm², Gradyent 77/40 mmHg, +/-++ AY
- (++) MY, LA 50 mm, PAB 42 mmHg

KAG

- Ciddi olmayan RCA ve Diagonal dal lezyonu

Olgu



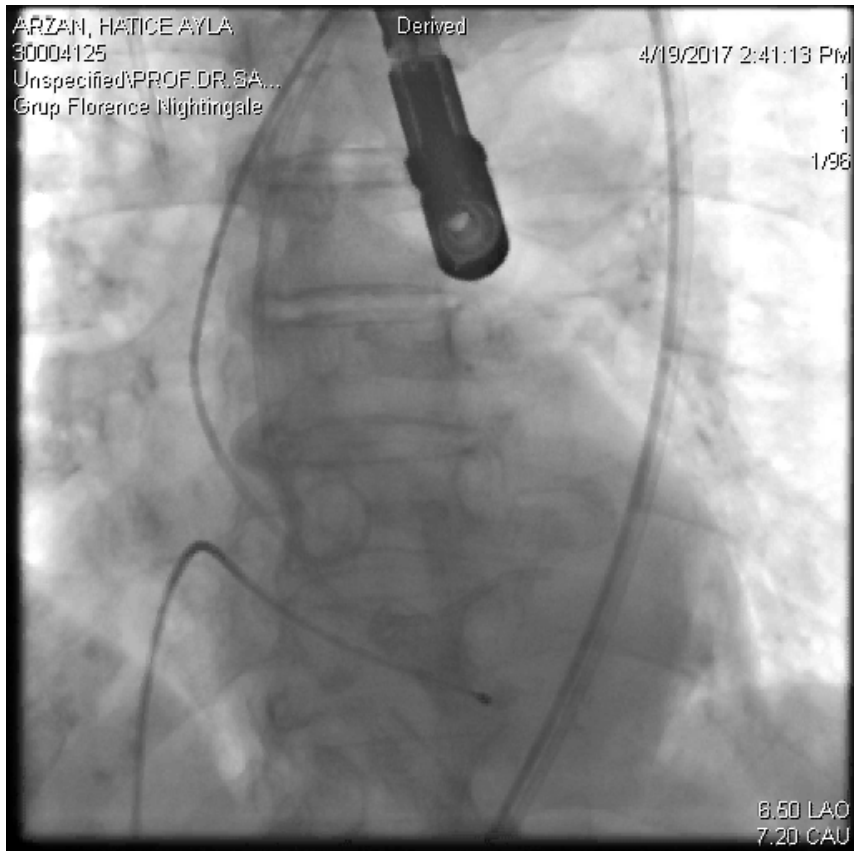

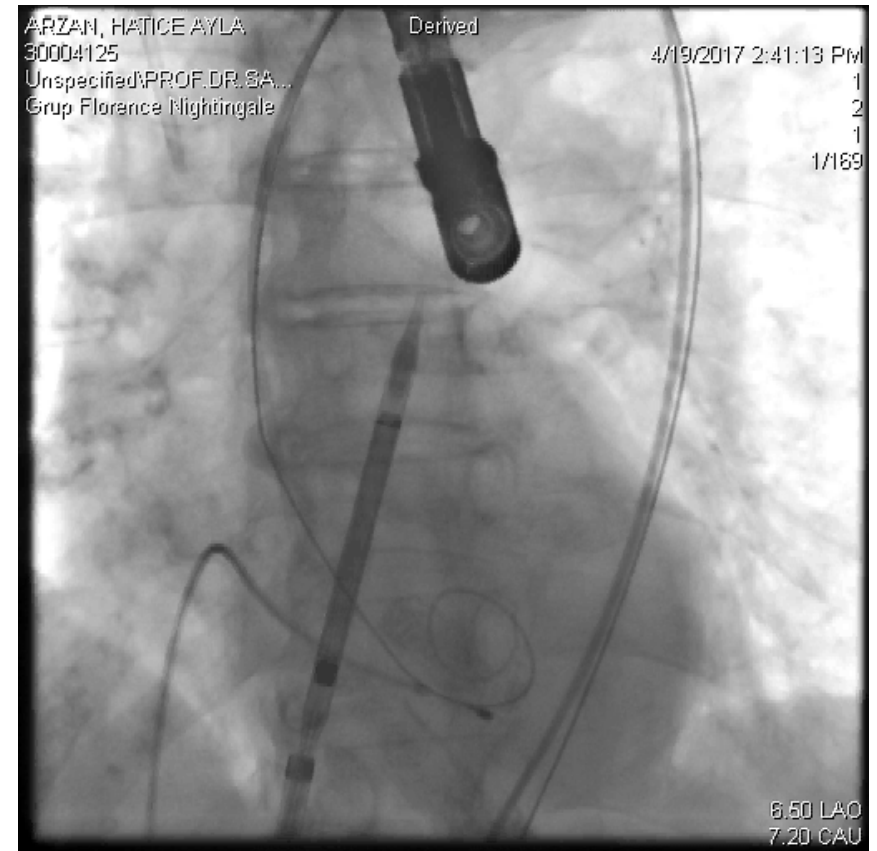

Olgu



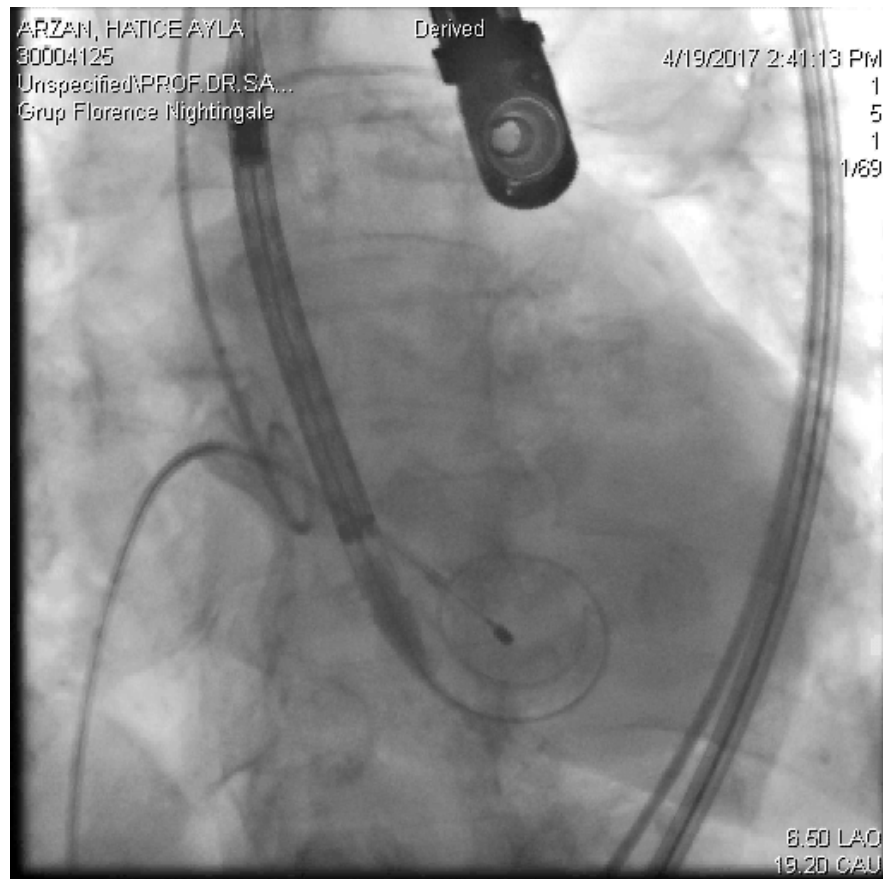

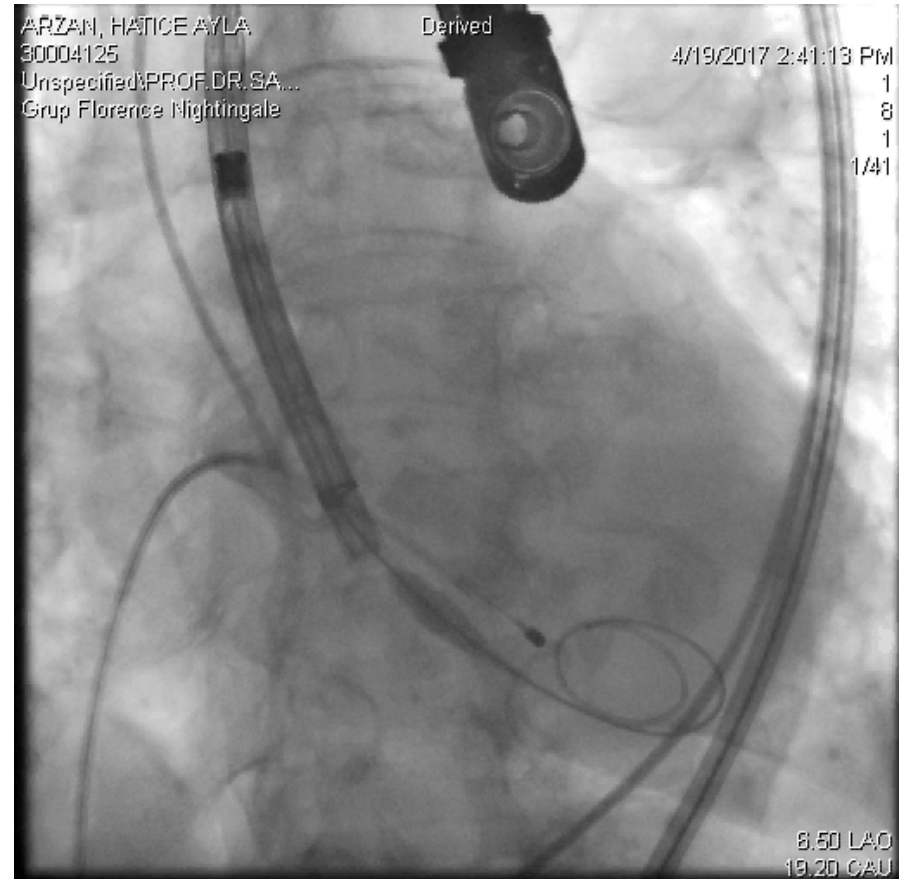

Olgu



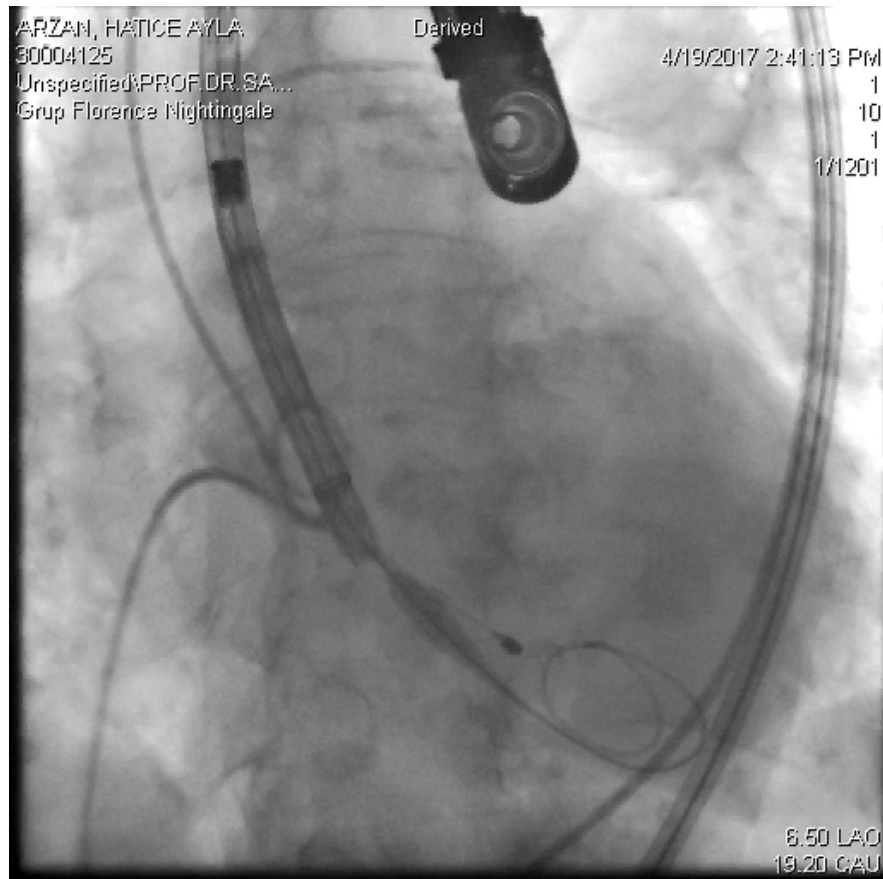

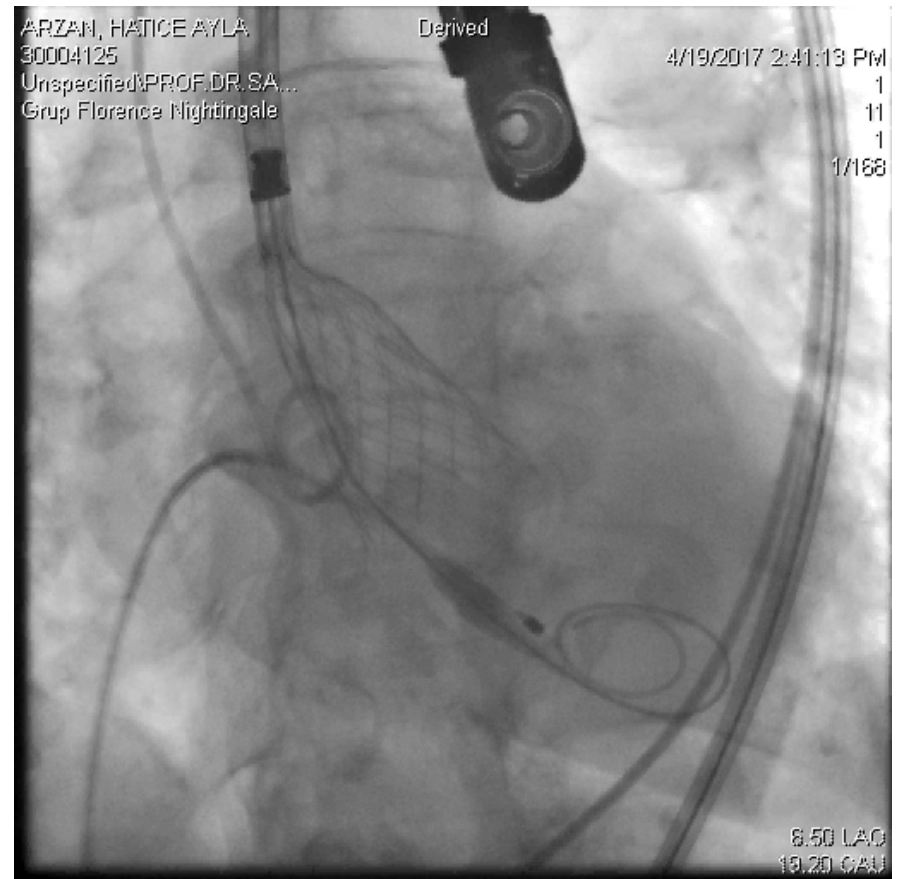

Olgu



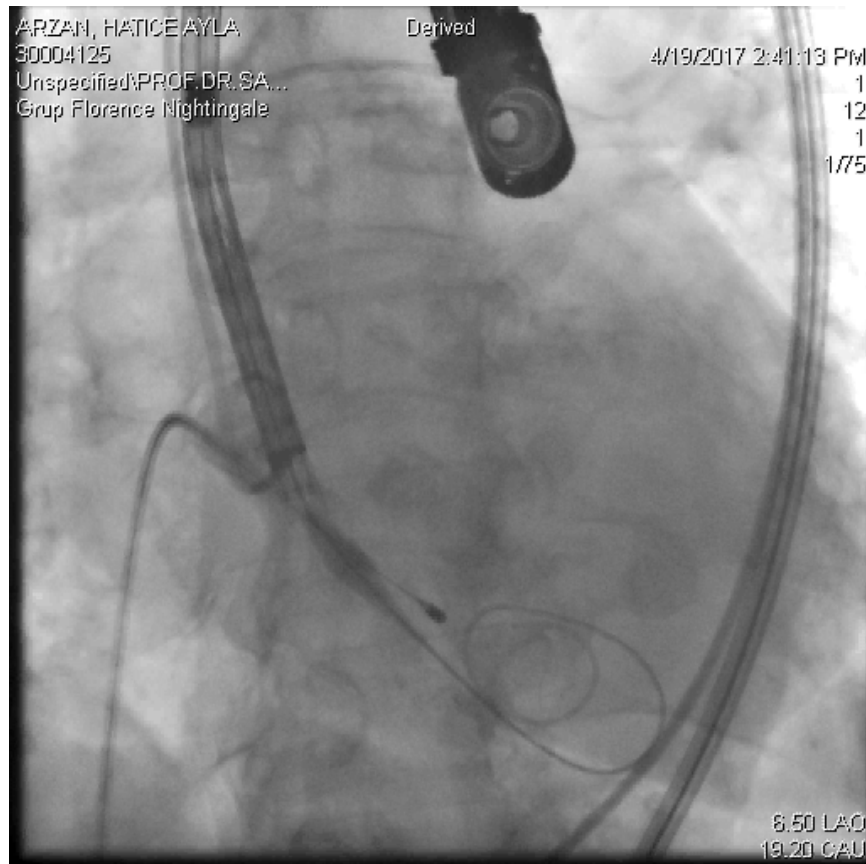

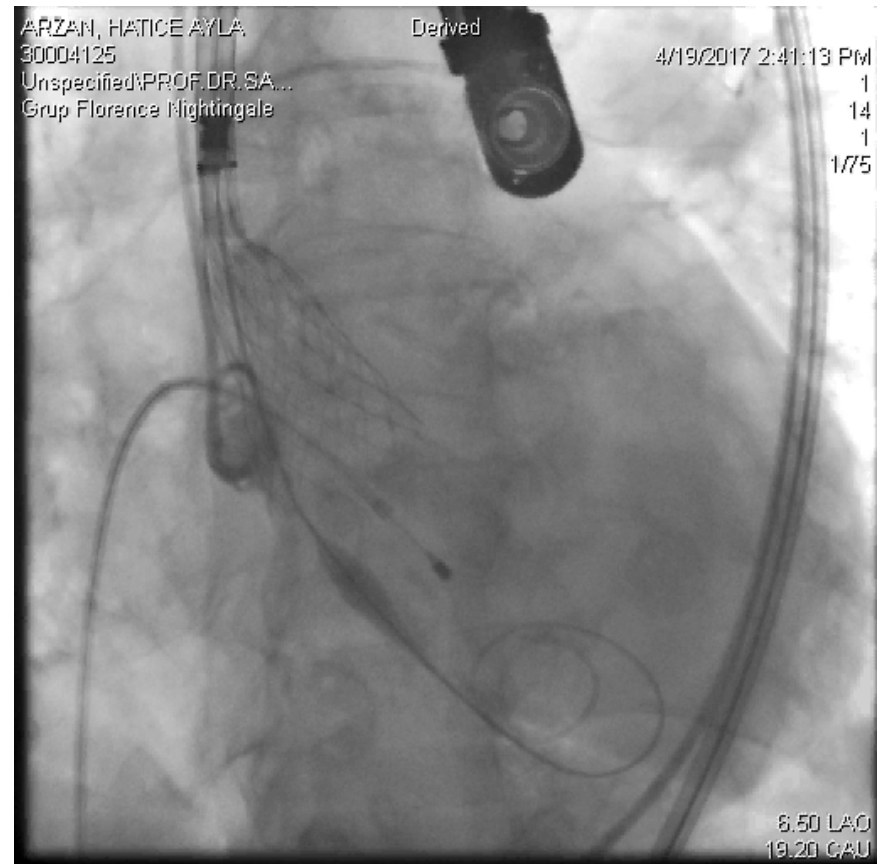

Olgu



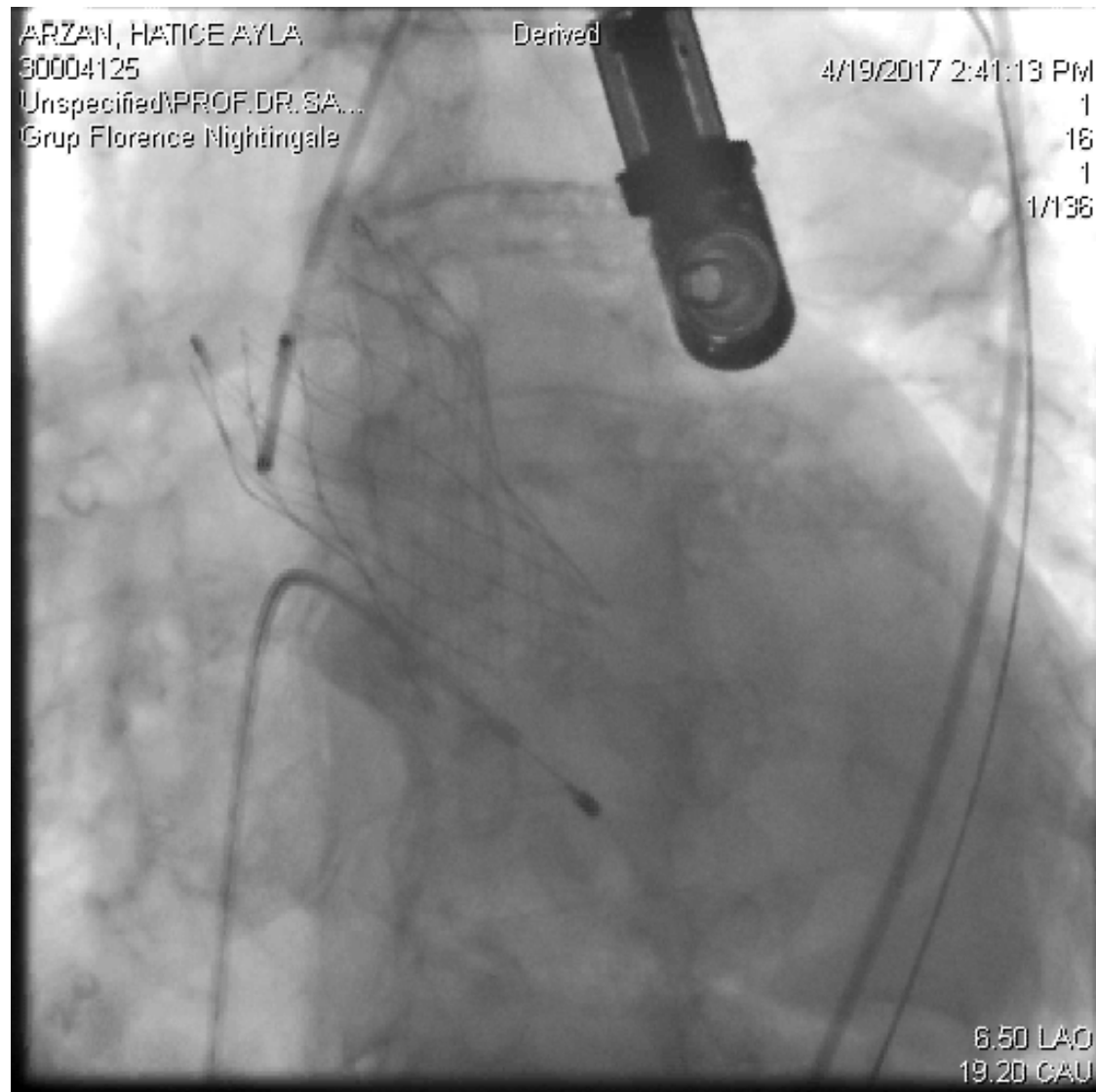

Olgu





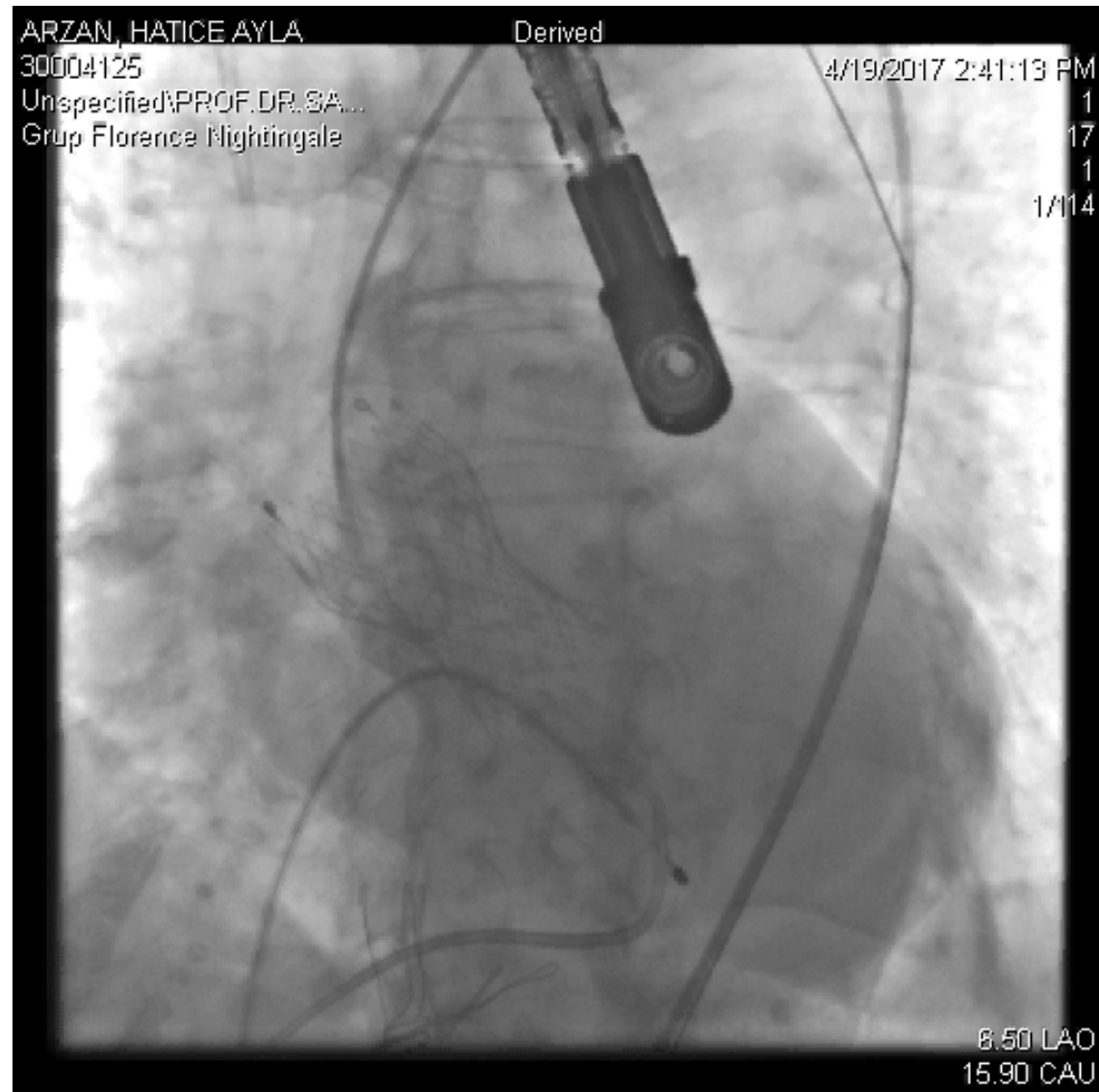

Teşekkürler...