

Kardiyoloji – Kalp Damar Cerrahisi Konseyi

Çok Damar Hastası

Dr. Sabri Demircan

Ondokuz Mayıs Üniversitesi Tıp Fakültesi
Kardiyoloji Anabilim Dalı, Samsun

Olgu Sunumu

- 49 yaş, erkek hasta
- Şikayeti: Göğüs ağrısı
- Hikayesi: Ani başlayıp persiste olan göğüs ağrısı nedeniyle dış merkezde acil servise başvuran hastaya akut inferior MI nedeniyle acil anjiyografi ve bir damara stent işlemi yapılmış.
- Özgeçmiş: Özellik yok
- Risk faktörü: Sigara

Olgu Sunumu



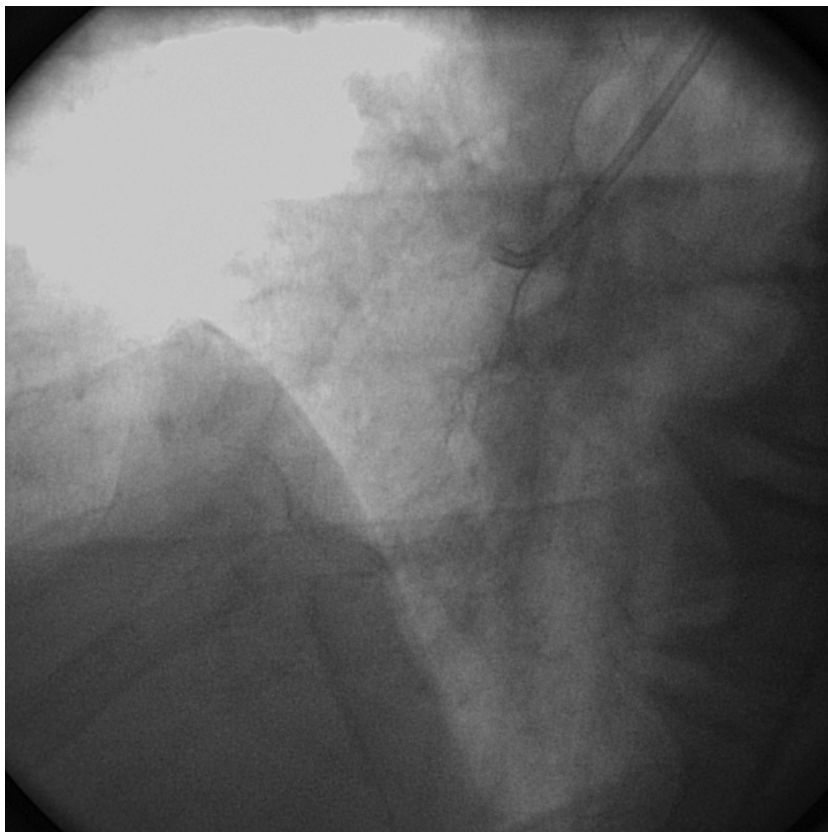

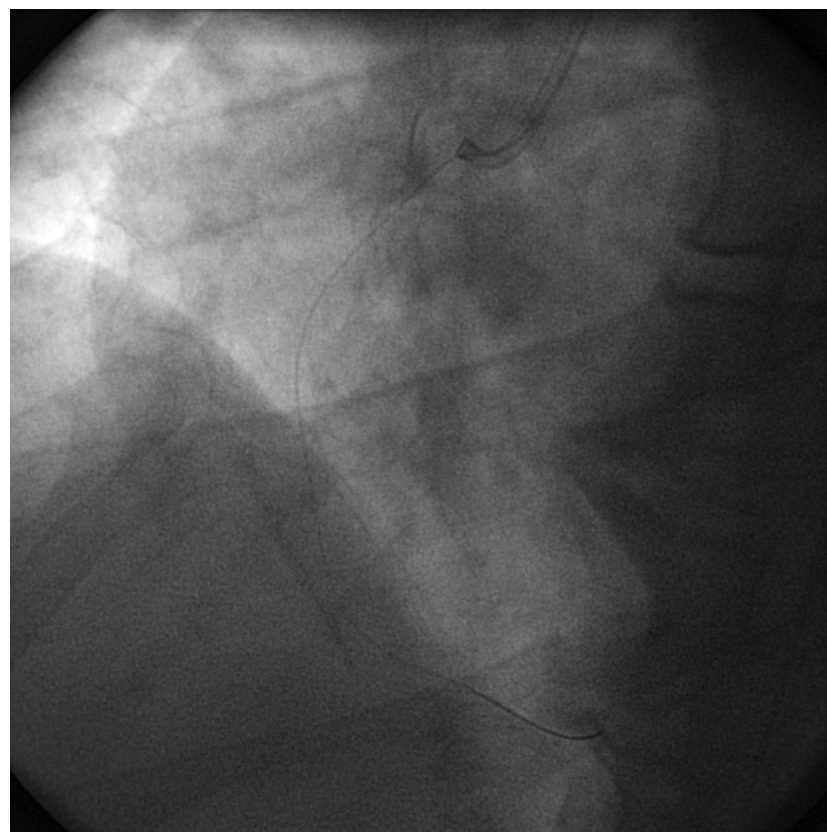

Olgu Sunumu



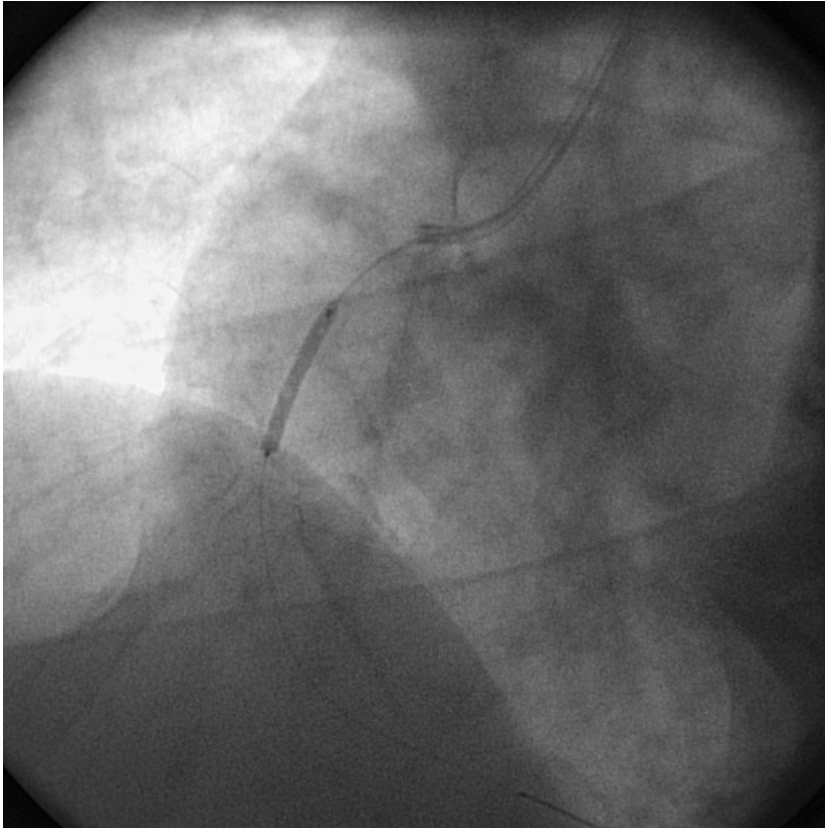

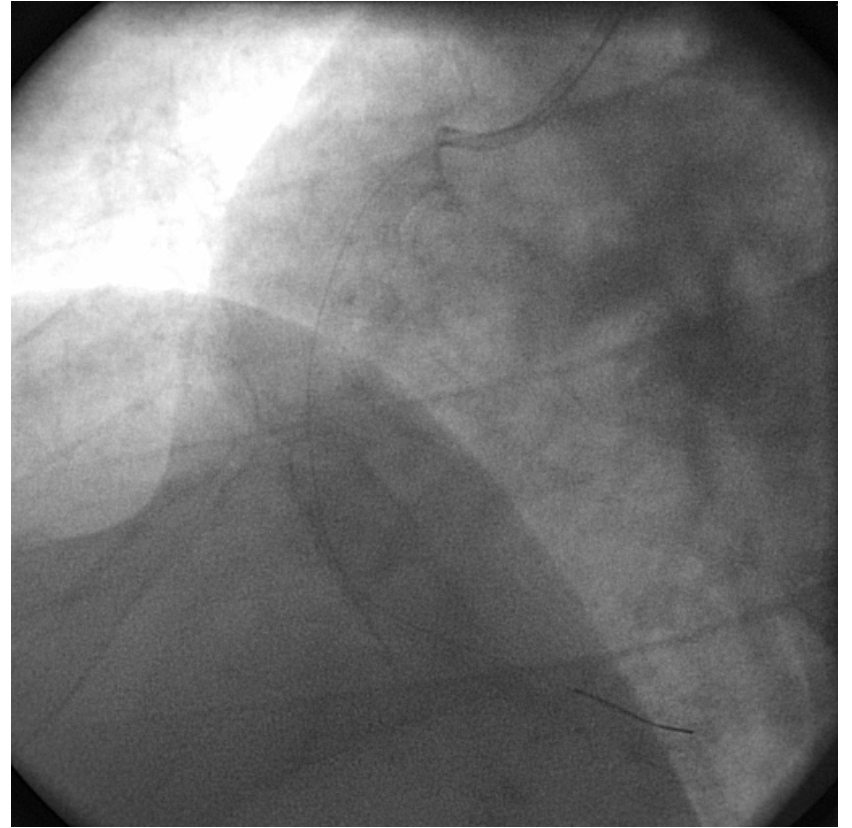

Olgu Sunumu



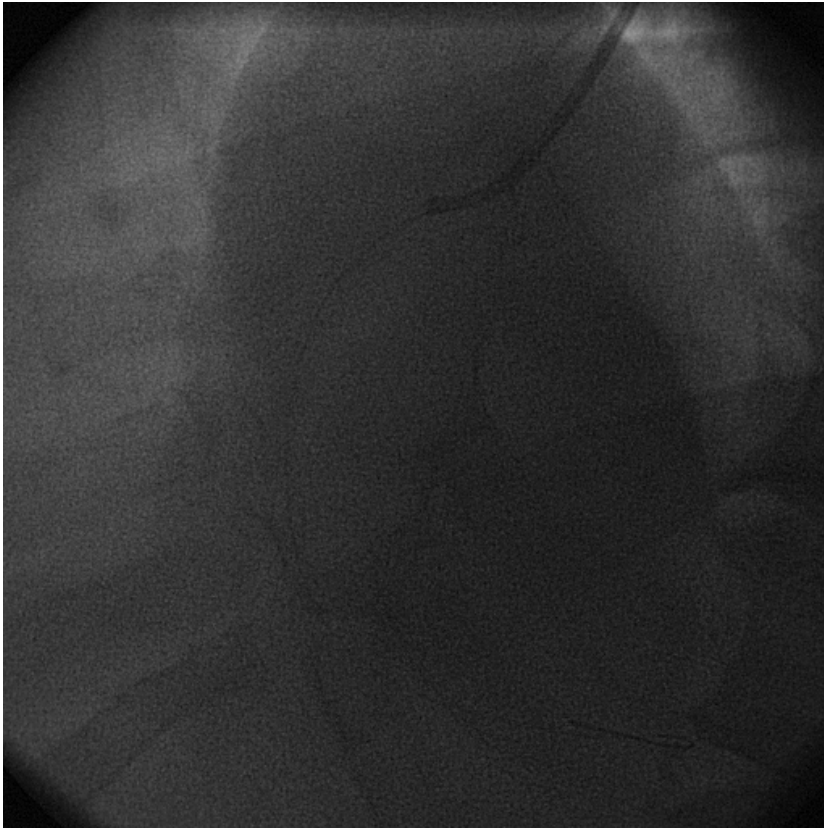

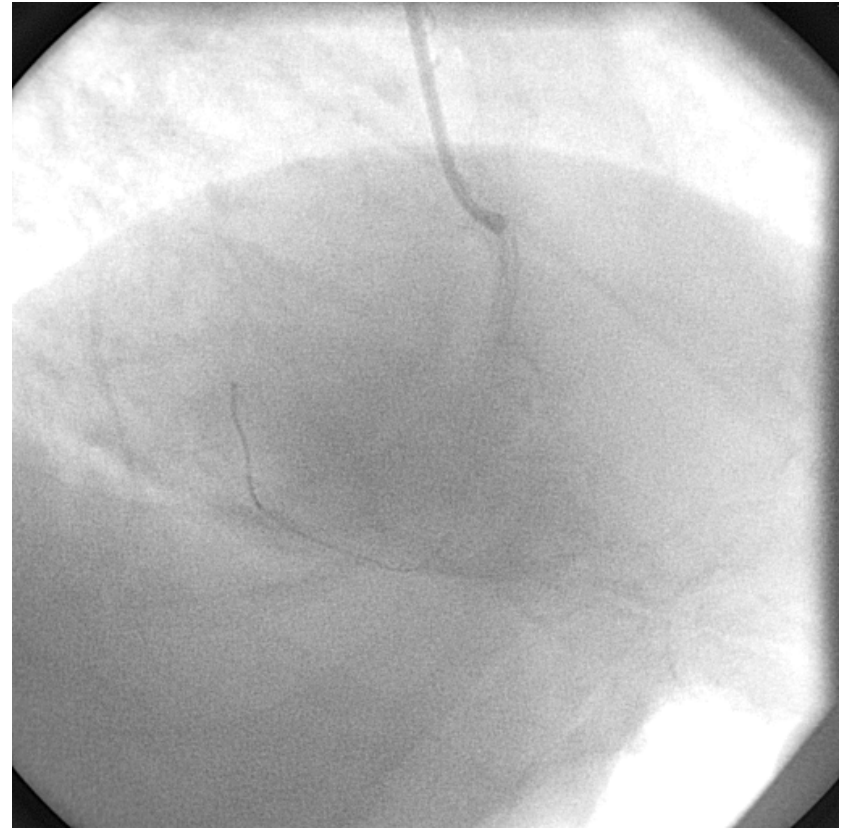

Olgu Sunumu



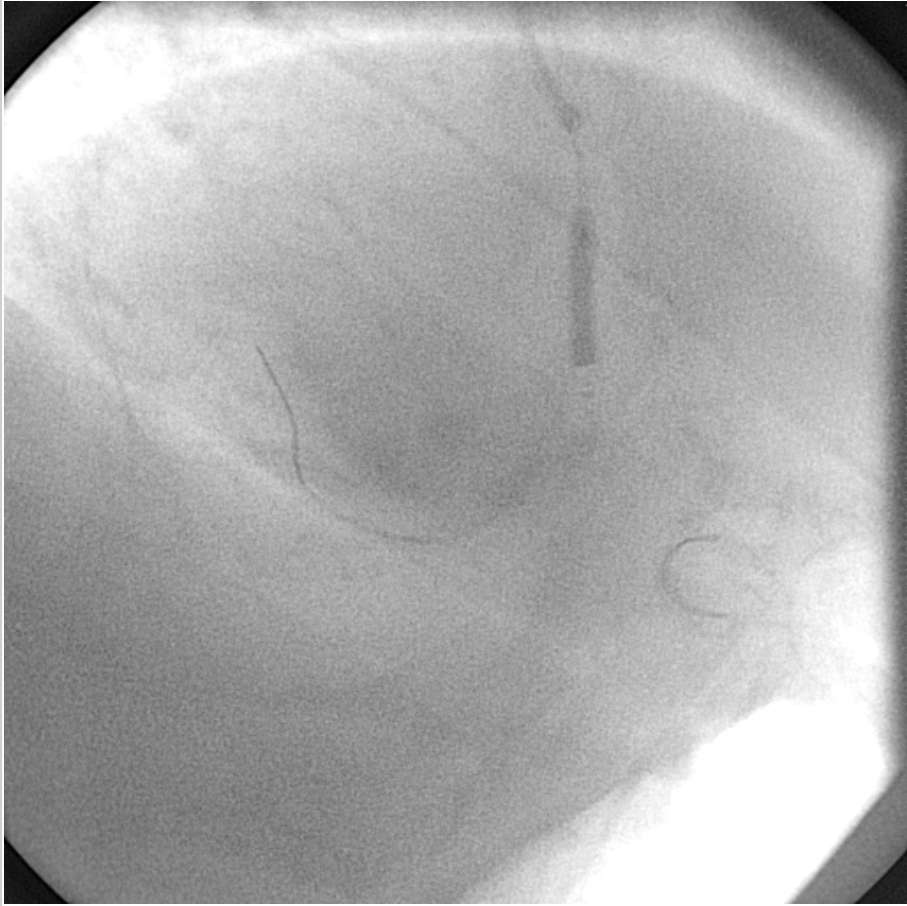

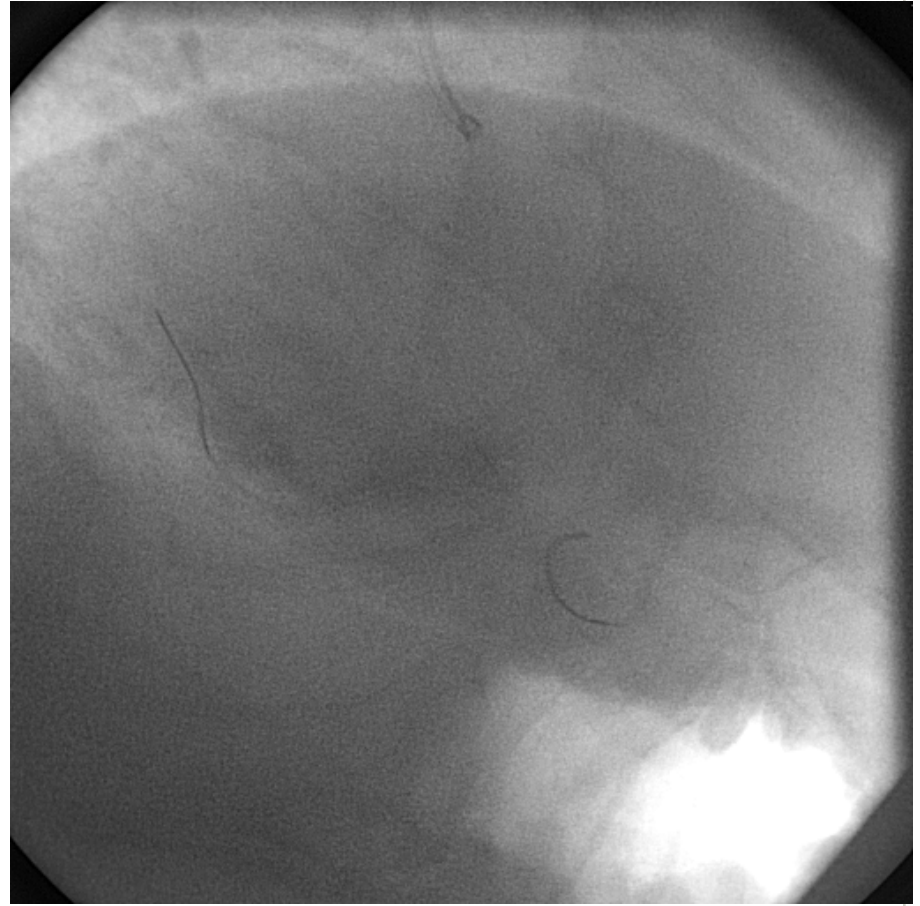

Olgu Sunumu



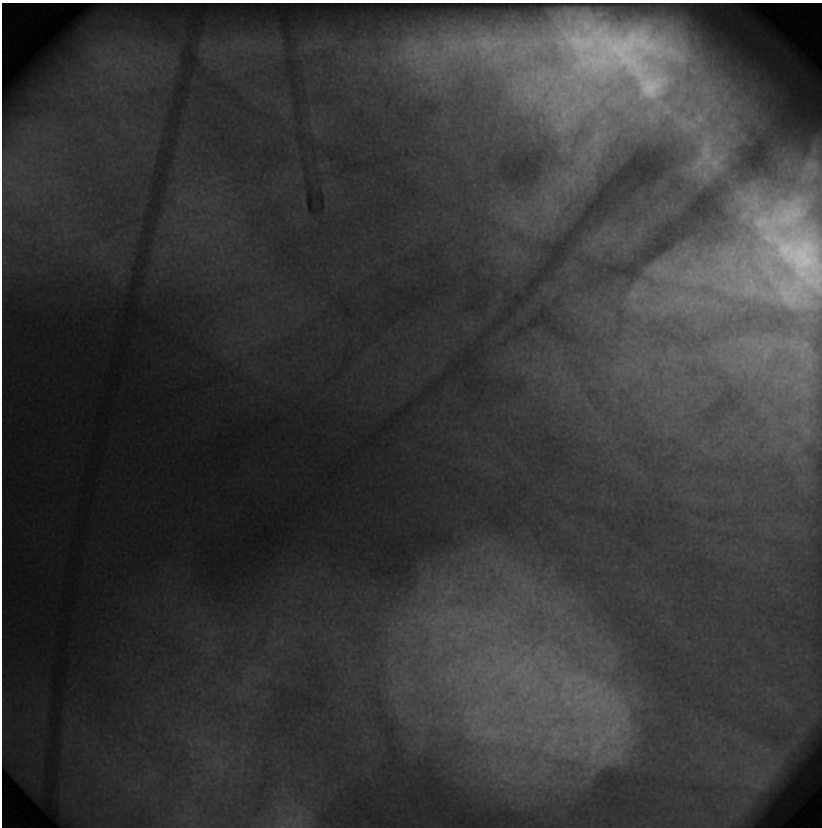

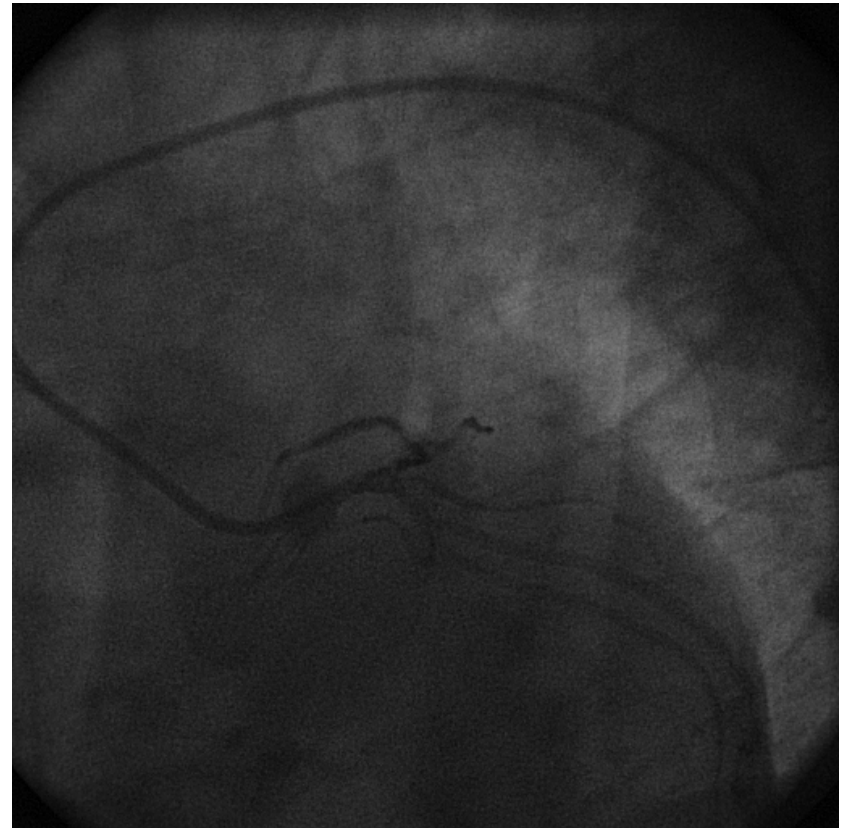

Olgu Sunumu



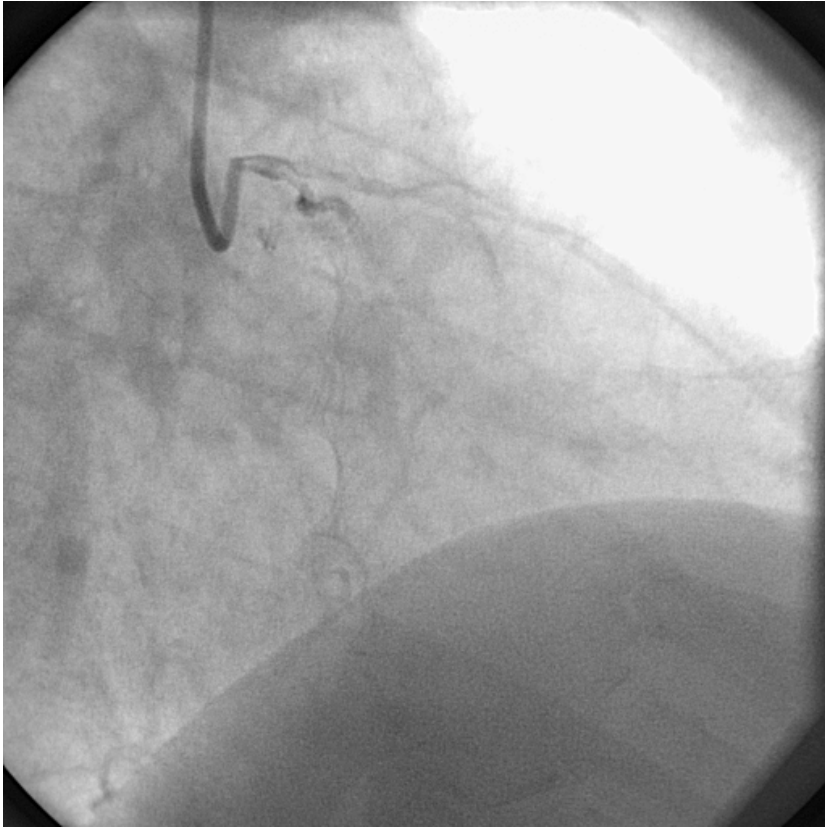

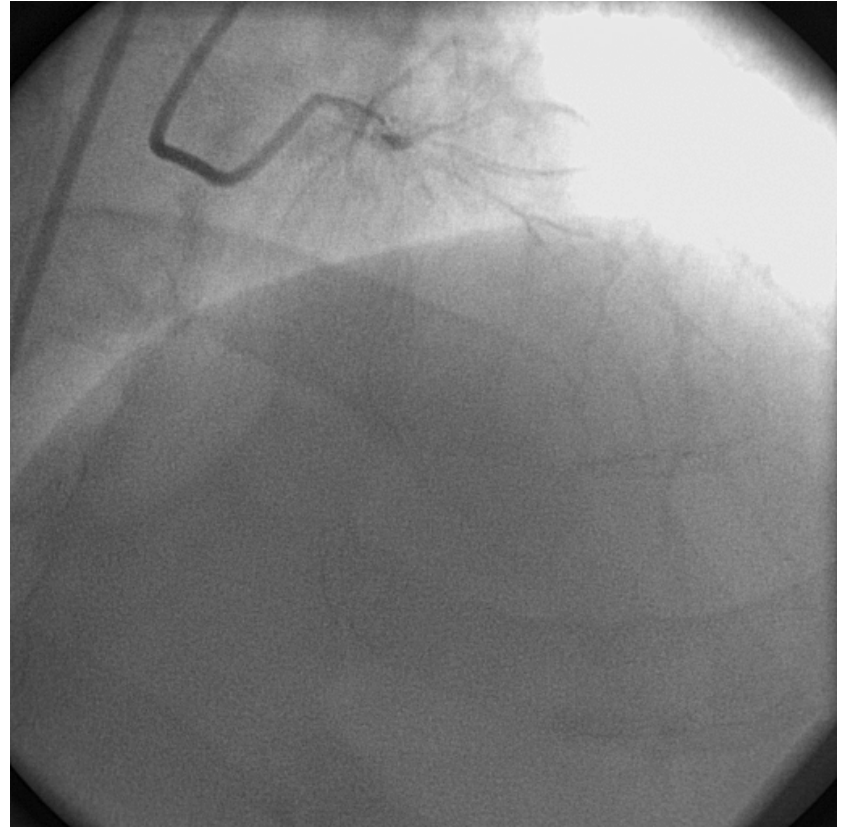

Olgu Sunumu



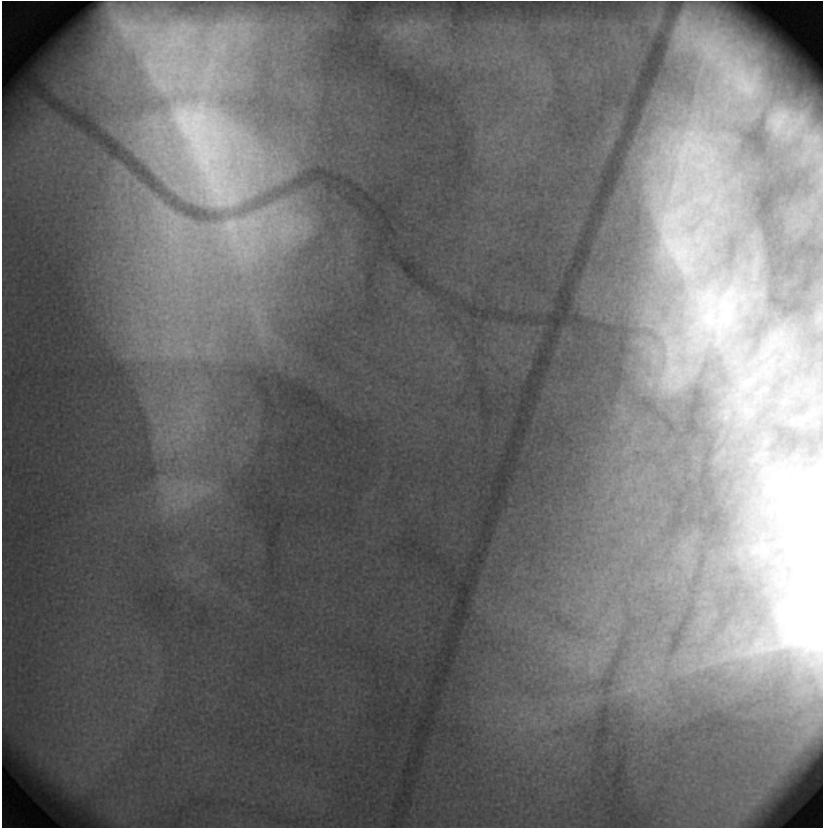

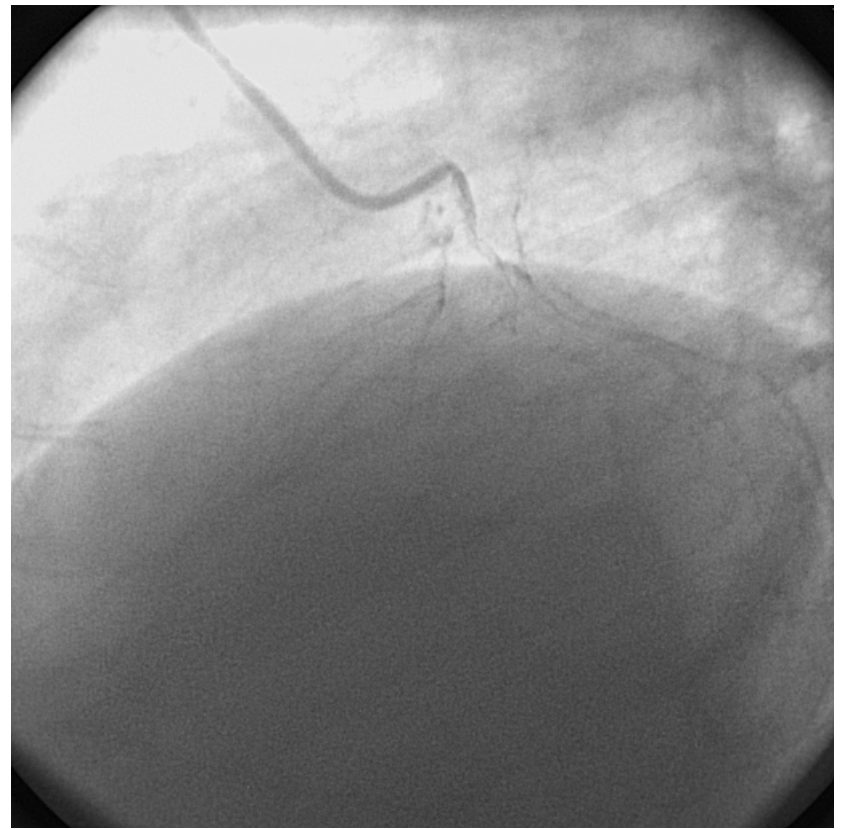

Olgu Sunumu

- Ekokardiyografi
 - EF % 50
 - Sol ventrikül çapları normal
 - İnferior duvarda hipokinezi

Ne Yapalım?

- Cerrahi
- Tamamlayıcı PKG
- Ne Zaman?

Olgu - MACCE



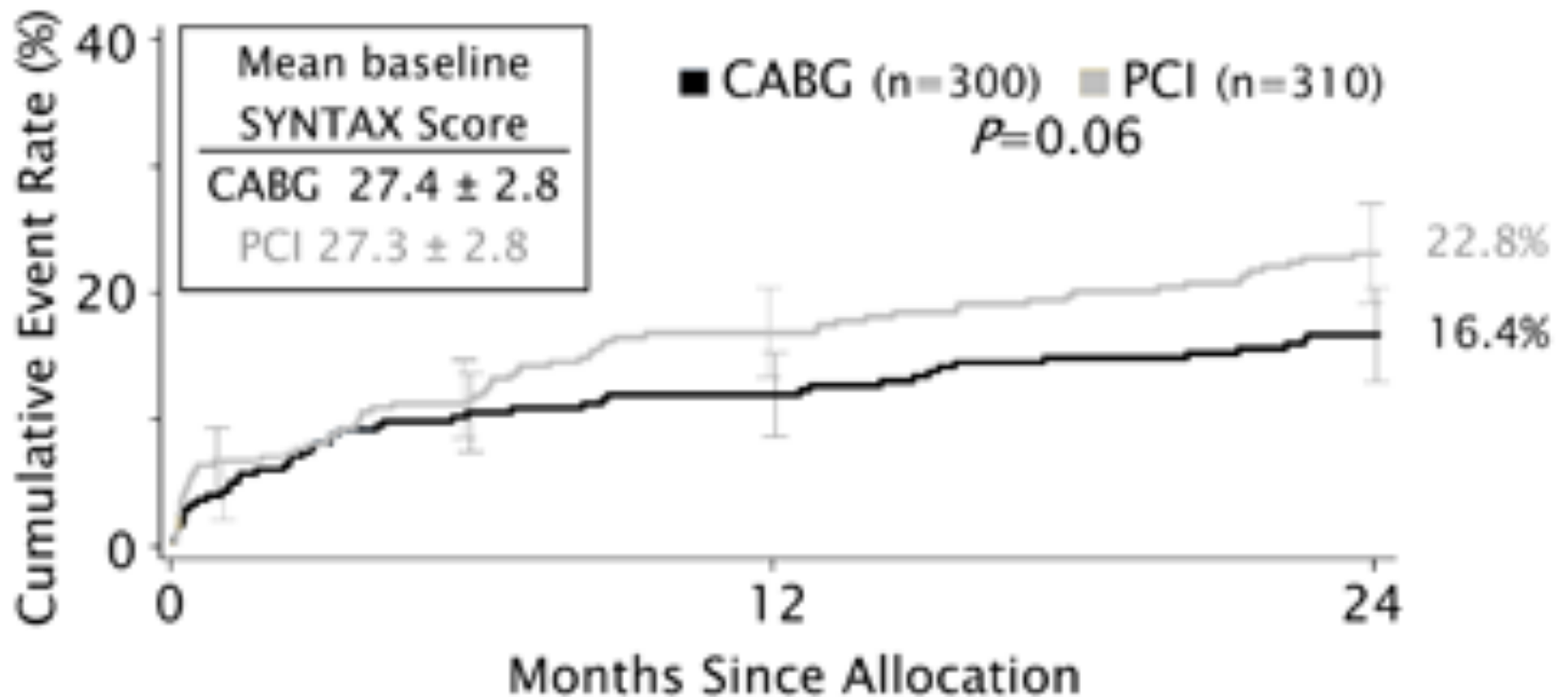

Syntax Skoru: 30

Olgu Sunumu

- Hastaya hastaneden çıkmadan önce;
 - LAD – LIMA
 - Ao – OM safen
 - Ao – RCA (PL) safen

koroner by-pass operasyonu yapılıyor.

Olgu Sunumu

- Cerrahiden 2 ay sonra hasta yine dış merkeze göğüs ağrısı ile başvuruyor.
- Medikal tedaviye rağmen yatış esnasında tekrarlayan göğüs ağrısı tarifliyor.
- Enzim yükselmesi yok

Olgu Sunumu

- Yine dış merkezde yapılan KAG'de LIMA-LAD anastomoz yerinde ciddi darlık, OM ve PL dala yapılan safen anastomoz yeri ve distalinde darlık tespit edilip merkezimize sevk ediliyor.
- Yatış esnasında istirahat halinde tekrarlayan anginal epizodlar ve nitrat infüzyonu

Olgu Sunumu



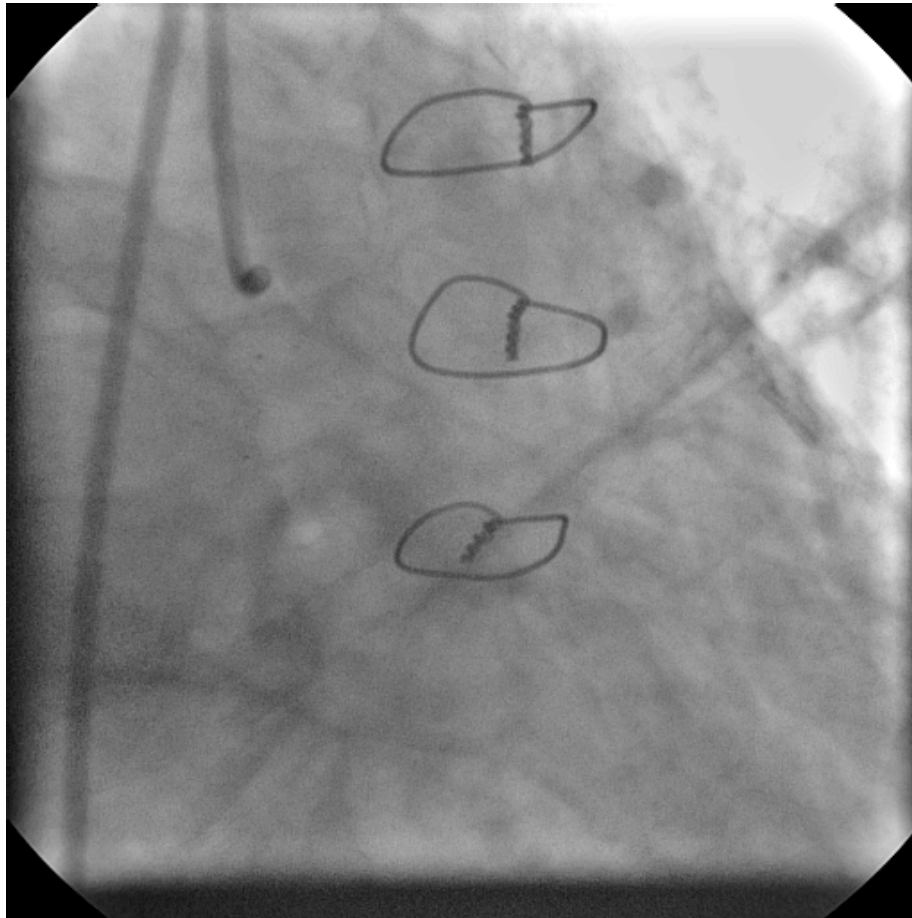

Olgu Sunumu



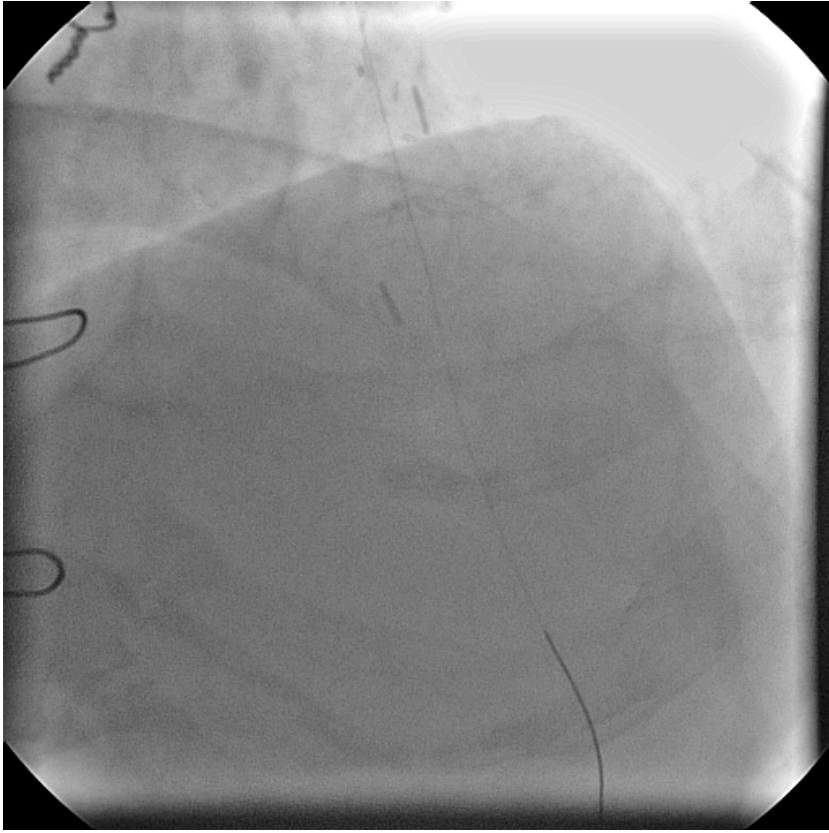

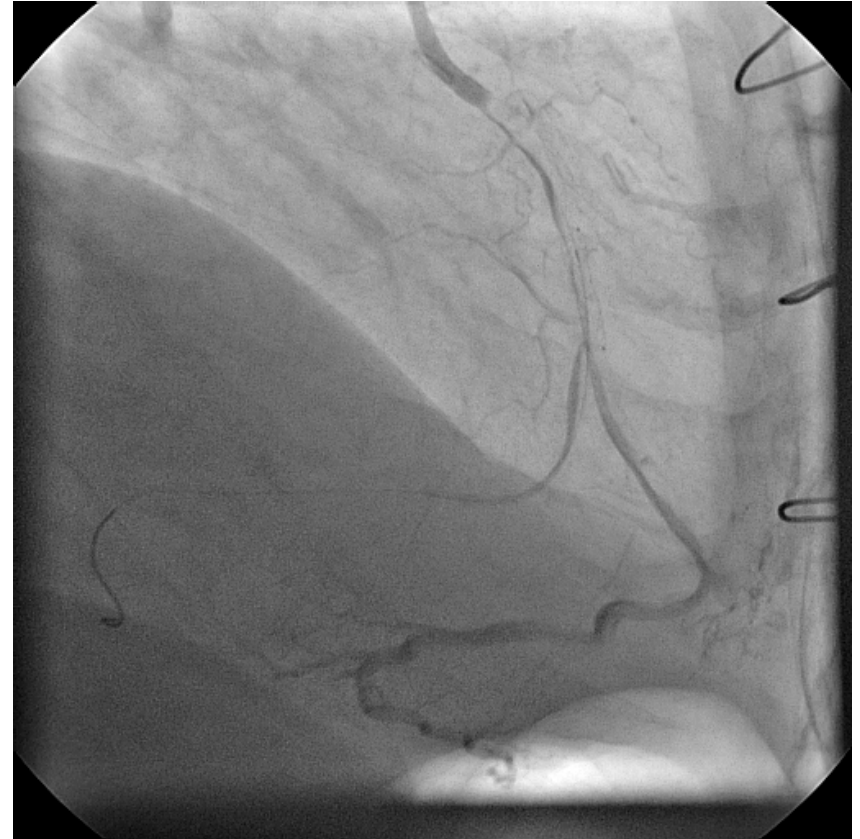

Ne Yapalım?

- Redo Cerrahi
- PKG

STS

• Procedure Name	Isolated CAB
• Risk of Mortality	5.975%
• Morbidity or Mortality	34.724%
• Long Length of Stay	9.979%
• Short Length of Stay	25.350%
• Permanent Stroke	0.571%
• Prolonged Ventilation	19.866%
• DSW Infection	0.236%
• Renal Failure	12.170%
• Reoperation	10.868%

Olgu Sunumu



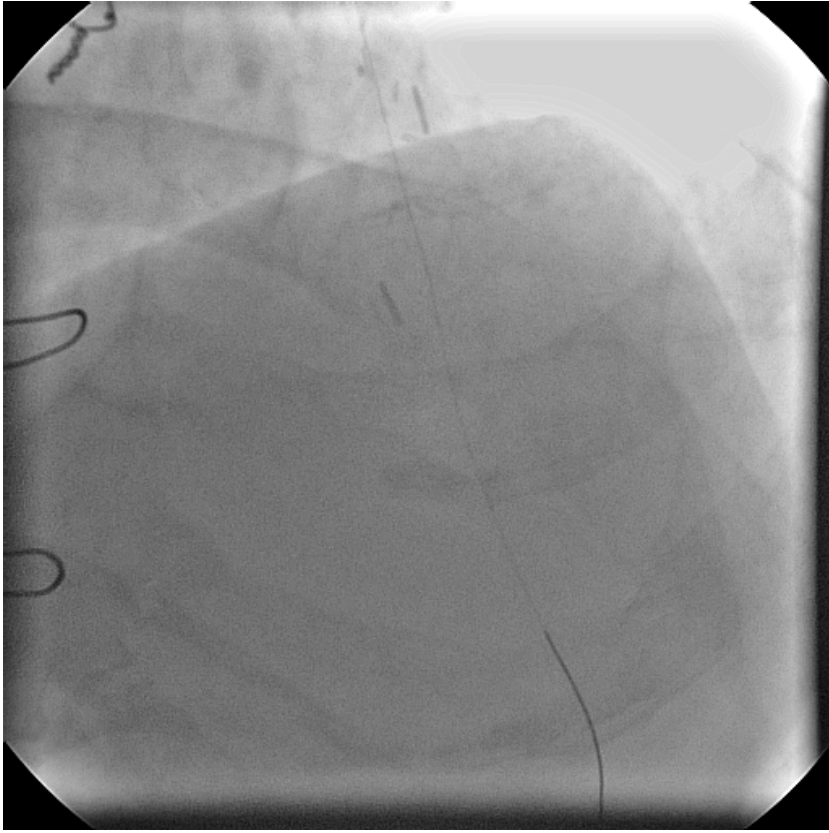

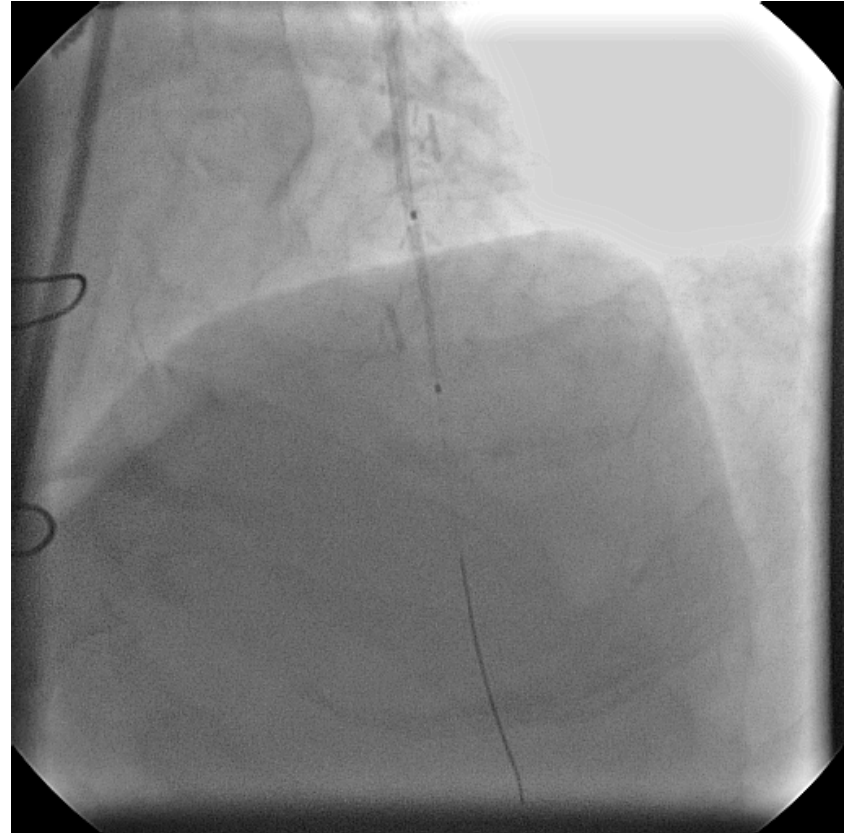

Olgu Sunumu



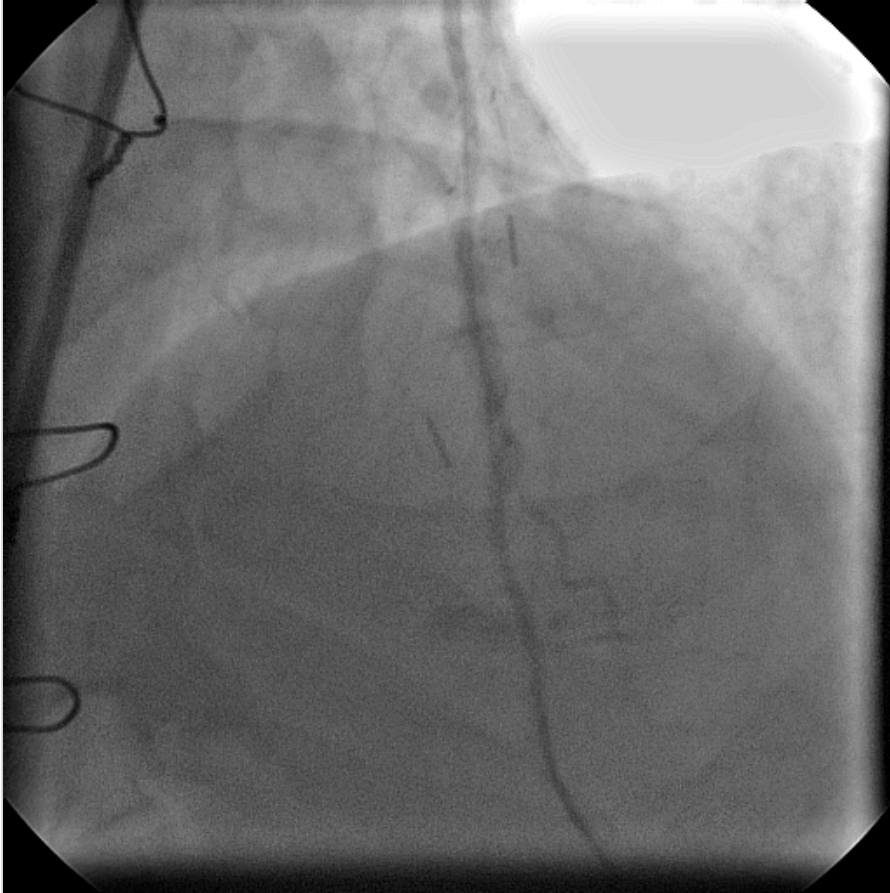

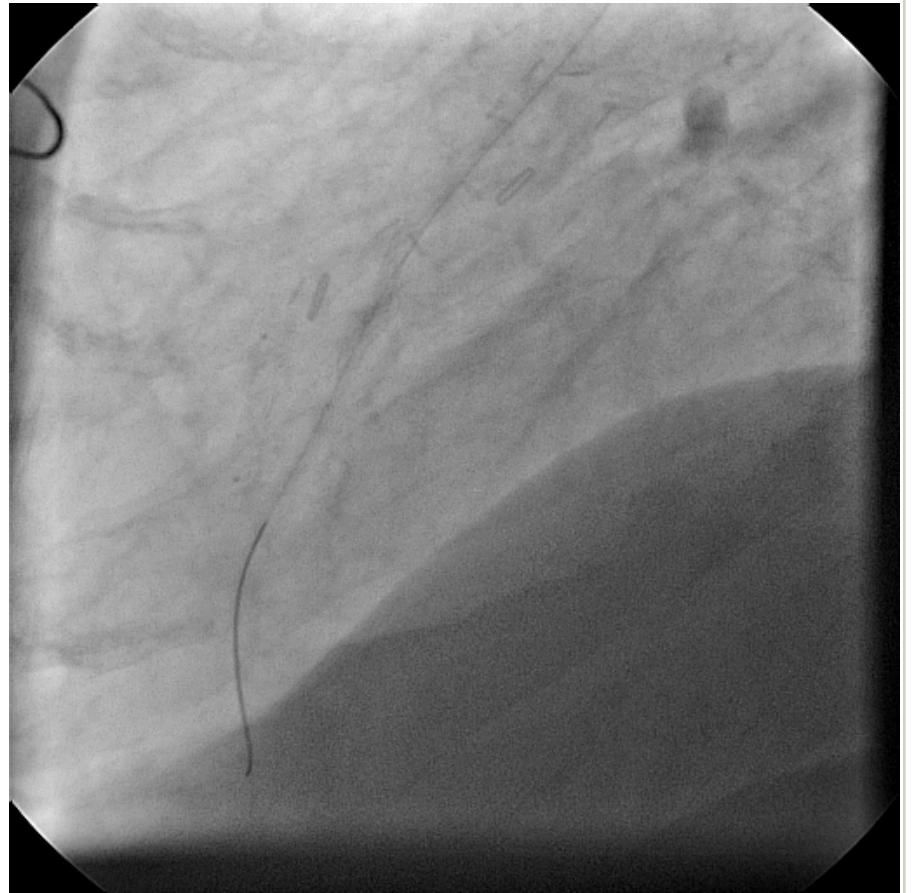

Olgu Sunumu



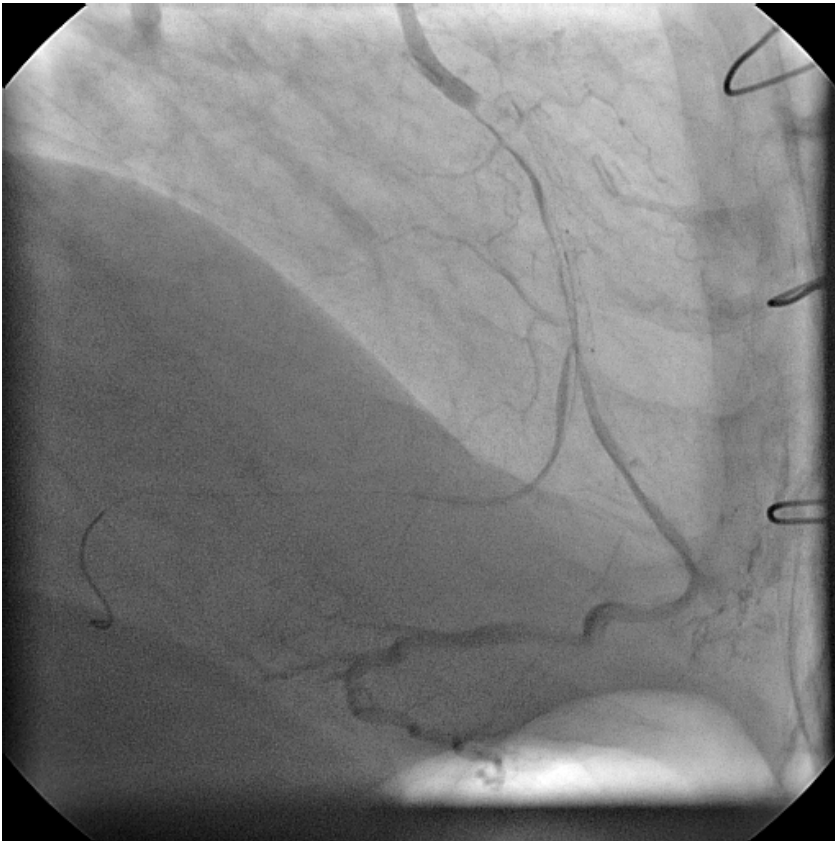

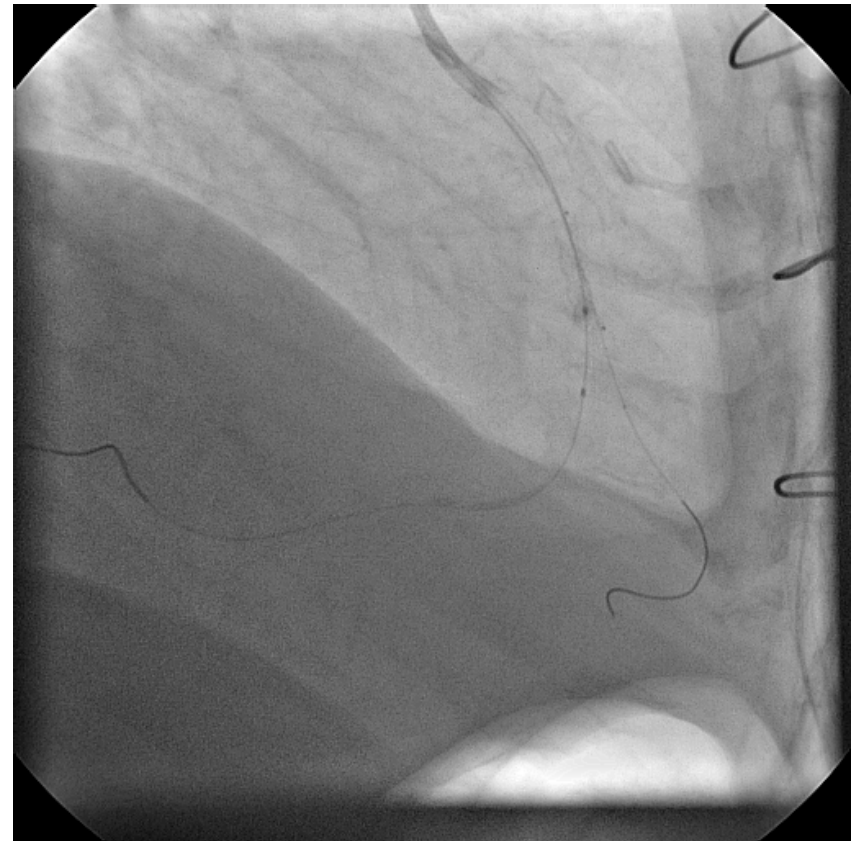

Olgu Sunumu



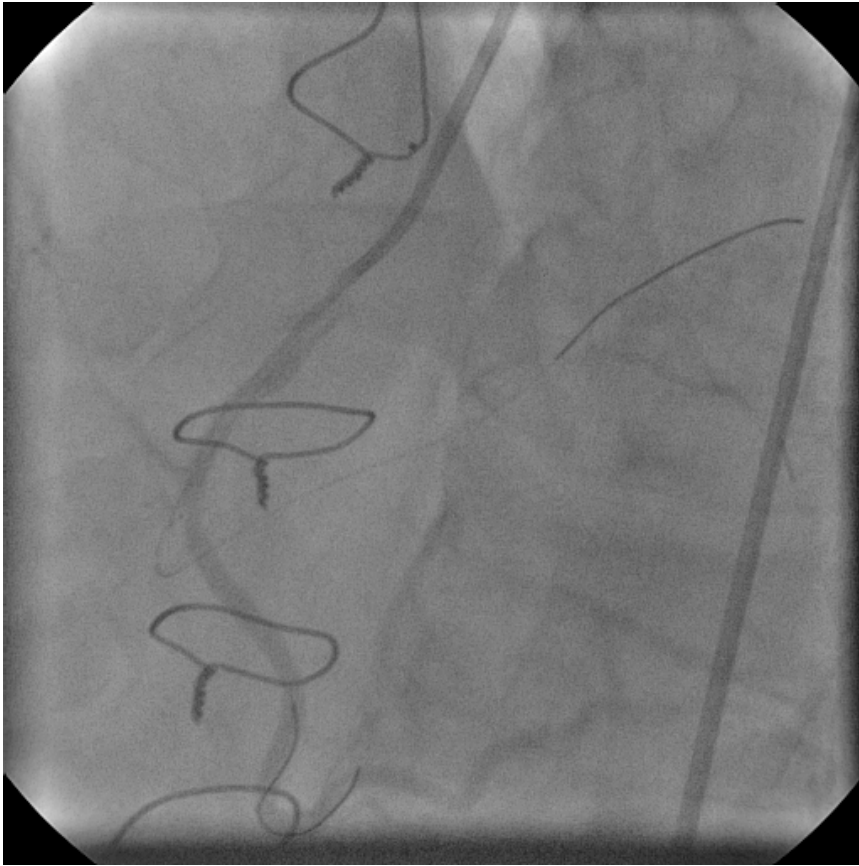

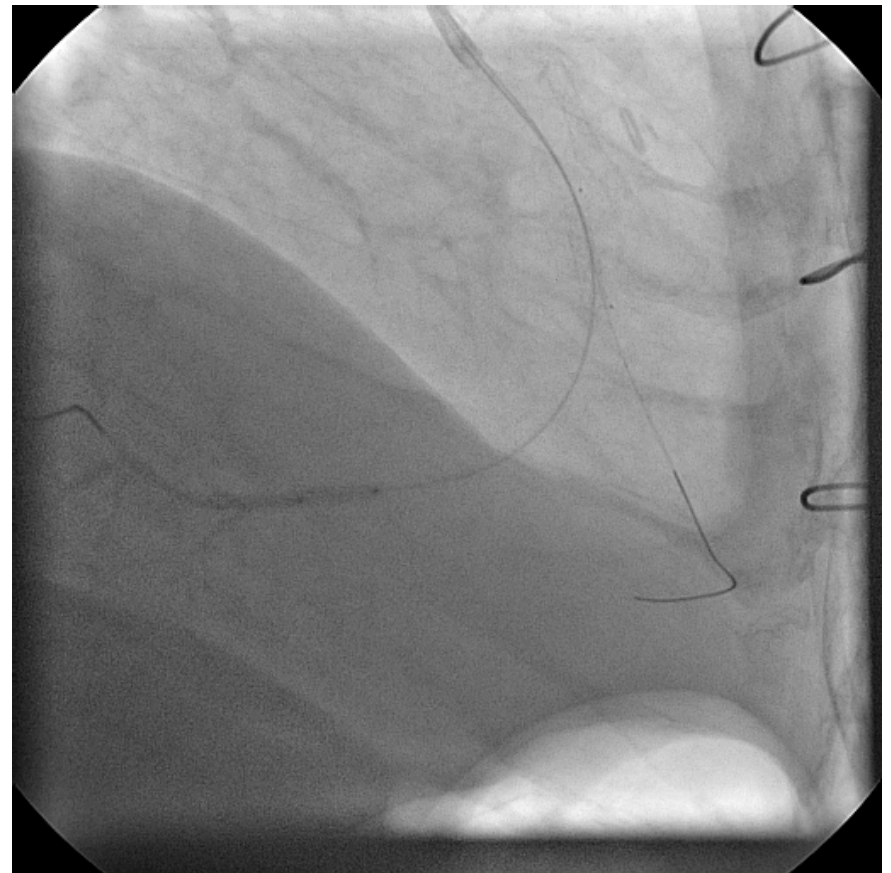

Olgu Sunumu



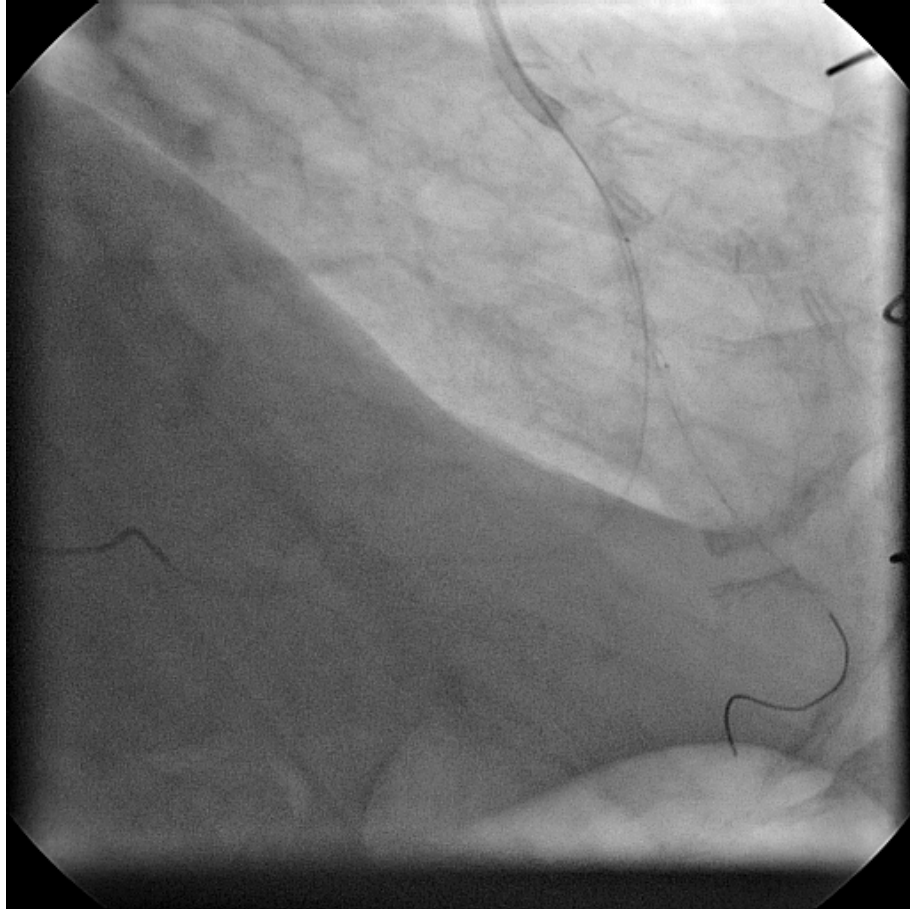

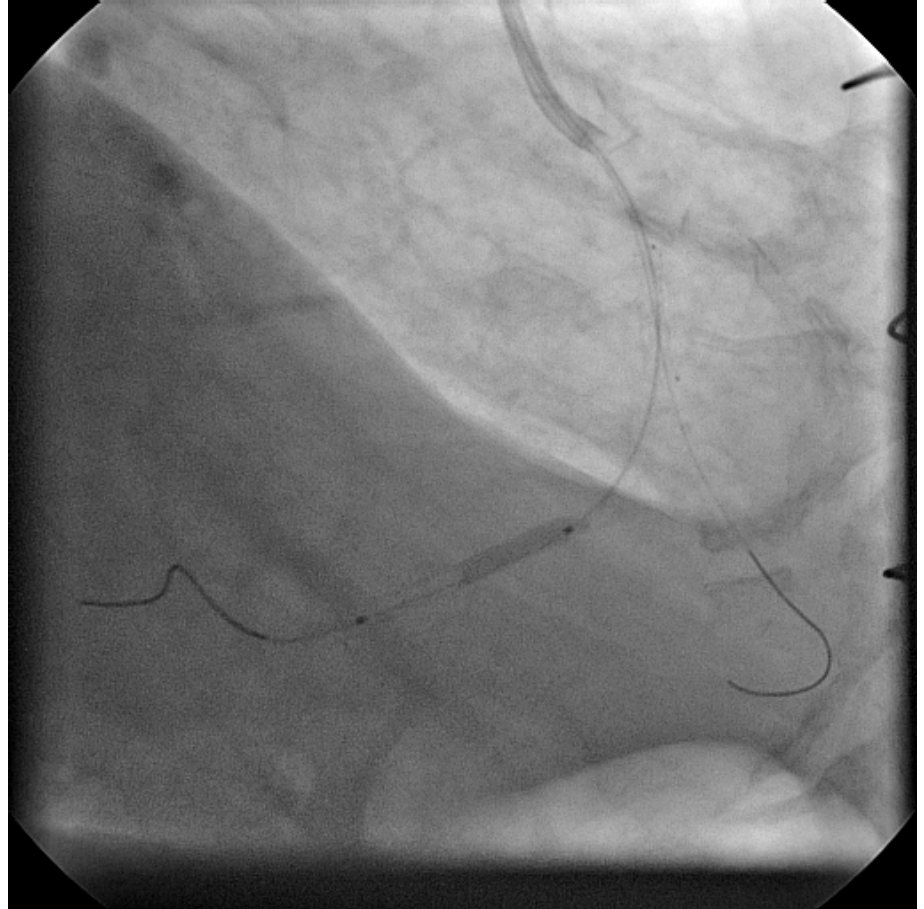

Olgu Sunumu



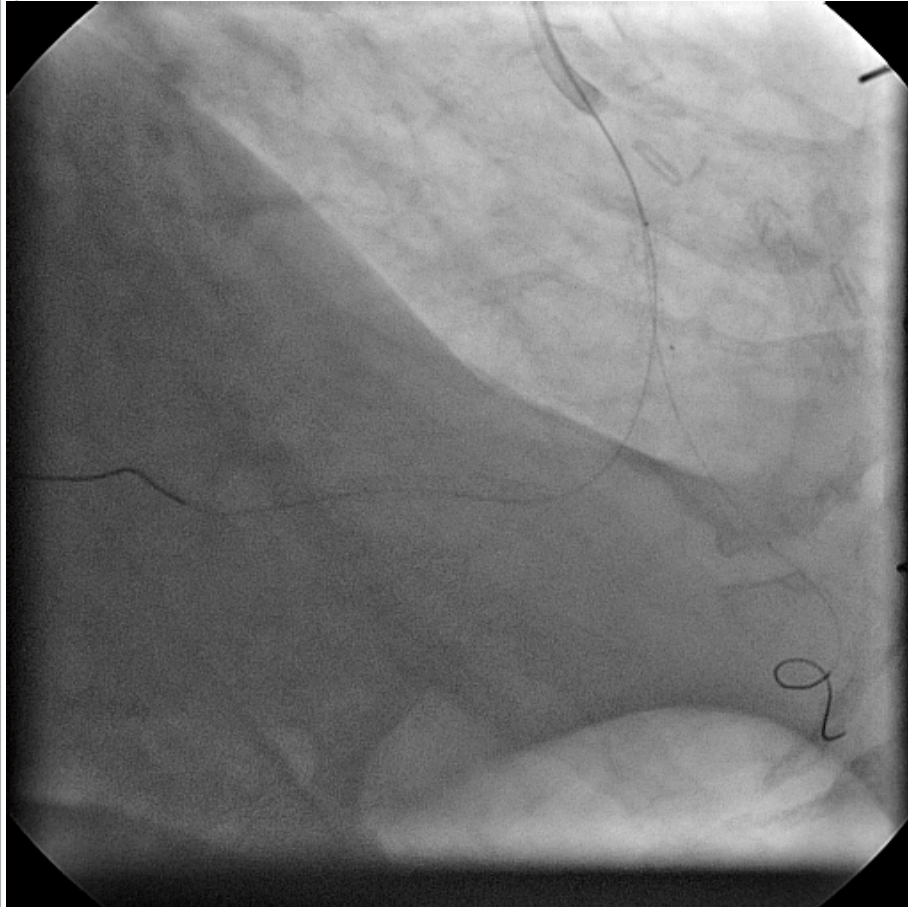

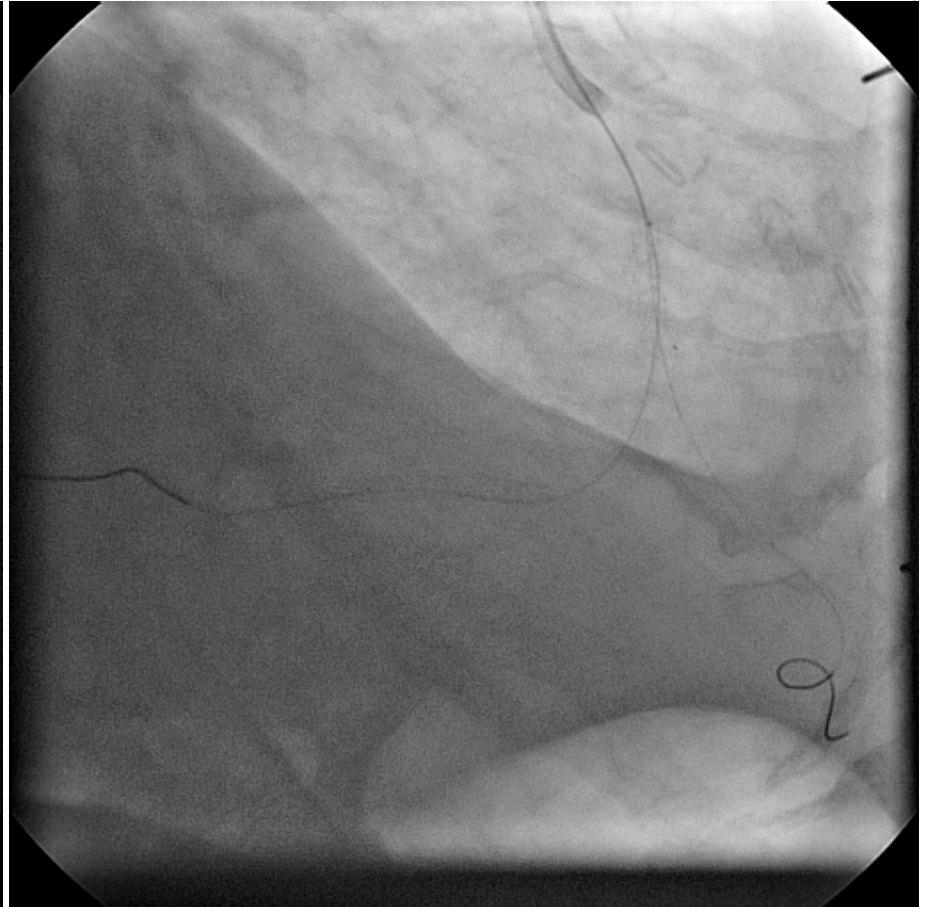

Olgu Sunumu



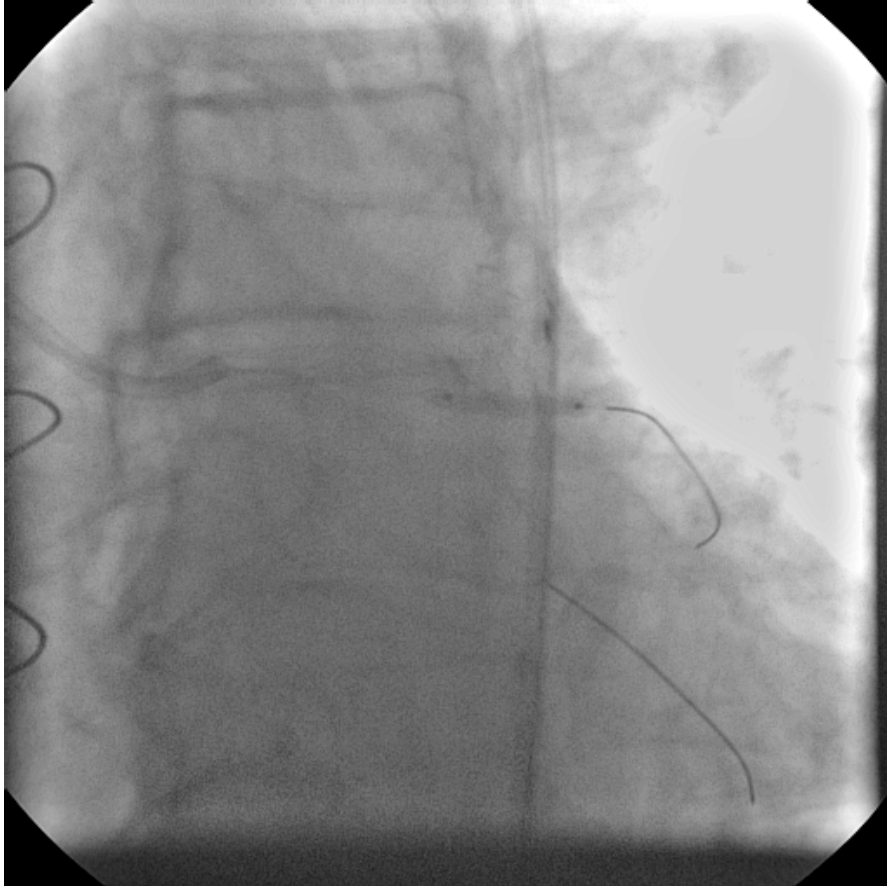

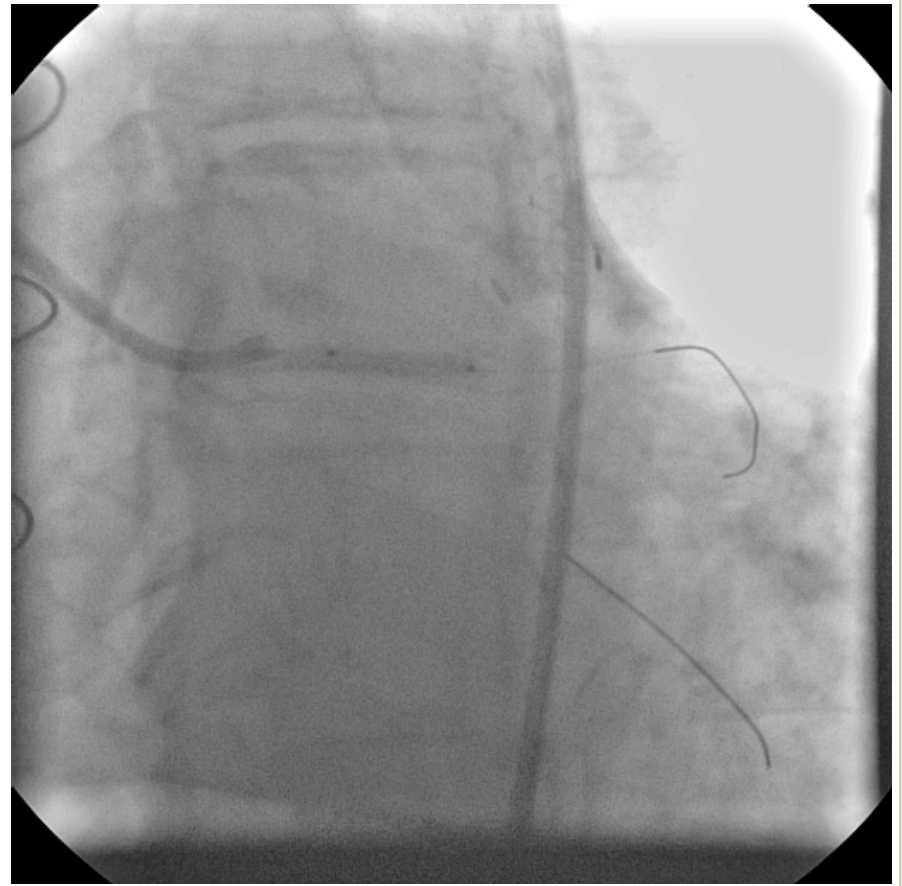

Olgu Sunumu



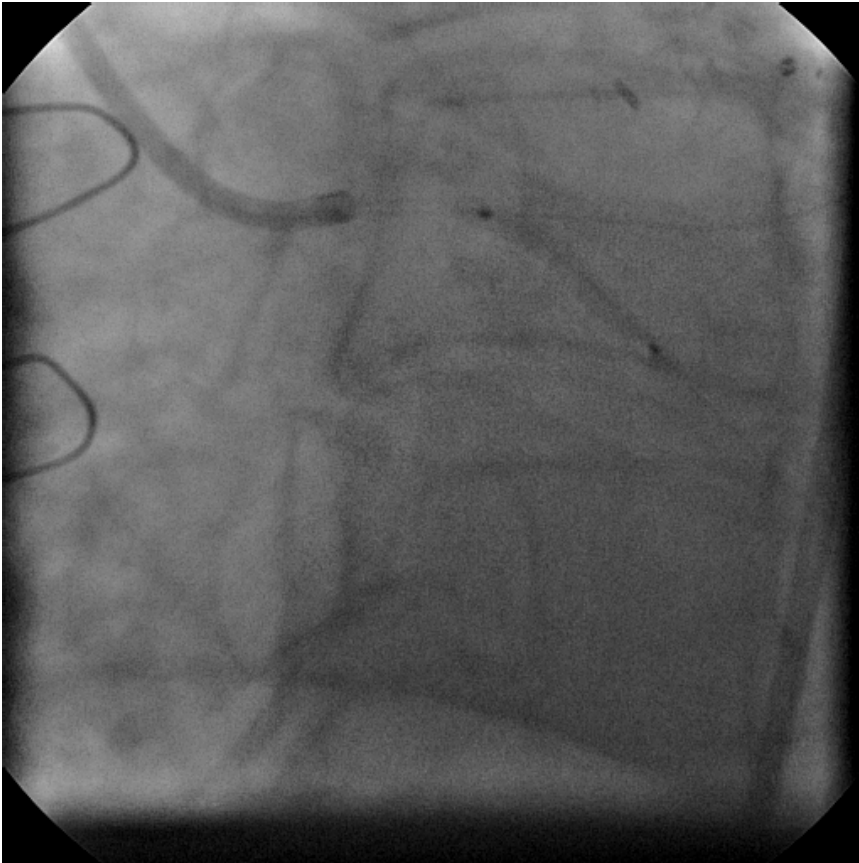

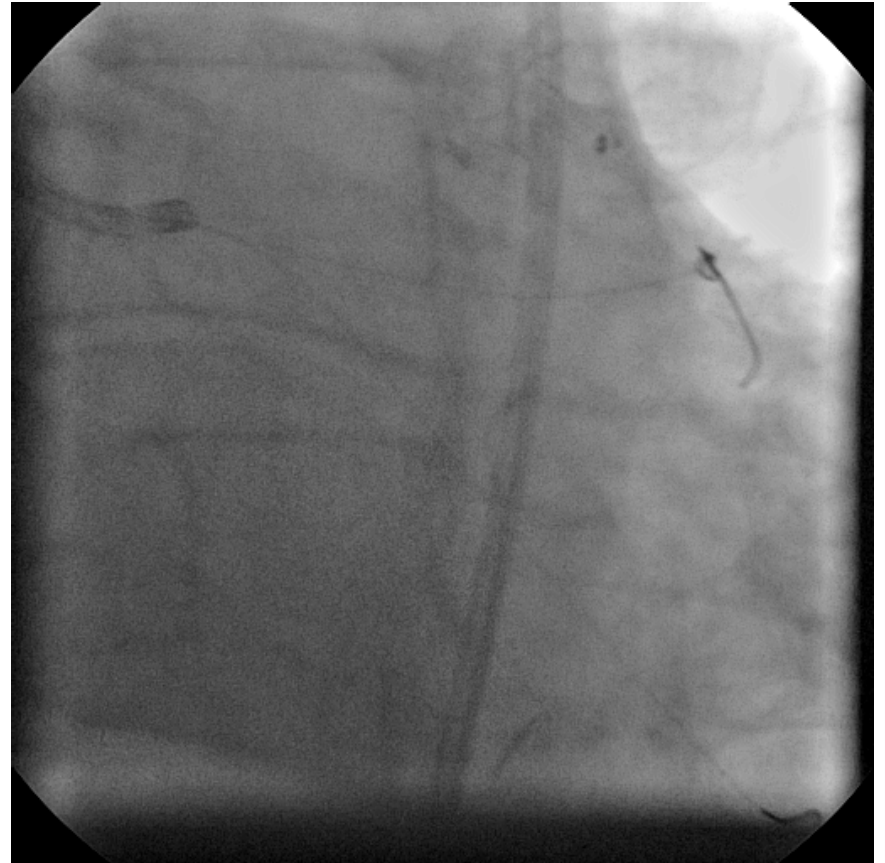

Olgu Sunumu



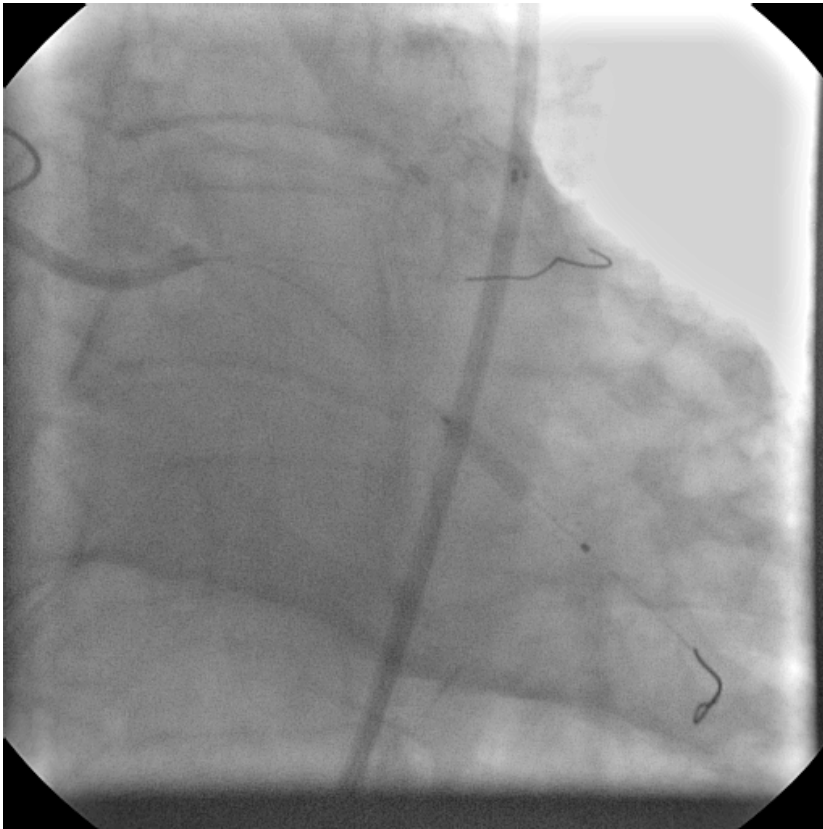

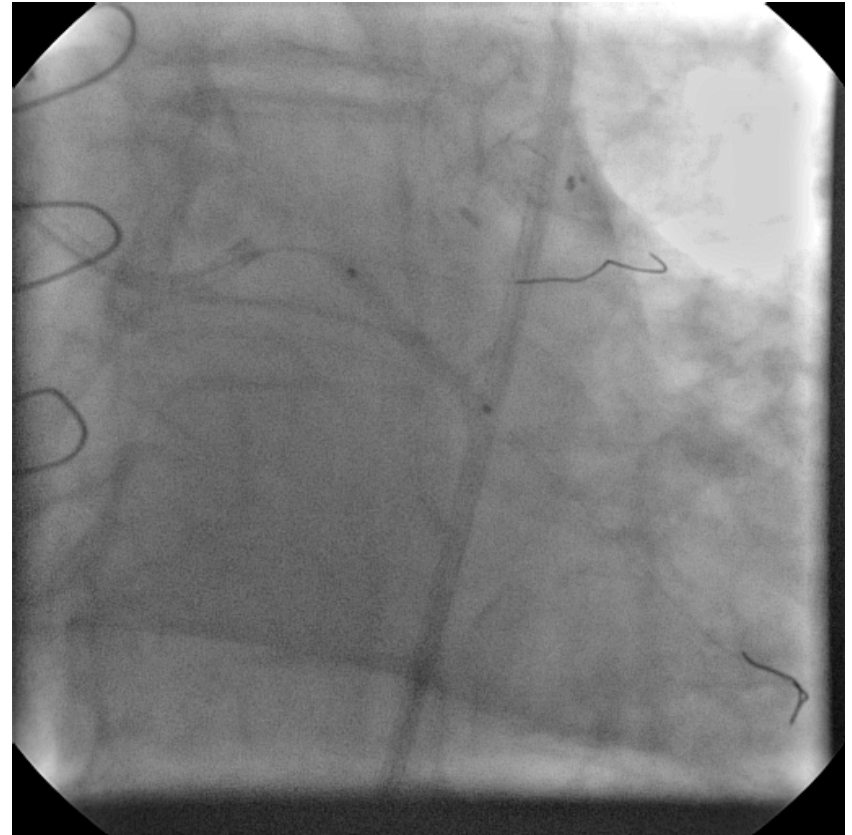

Olgu Sunumu



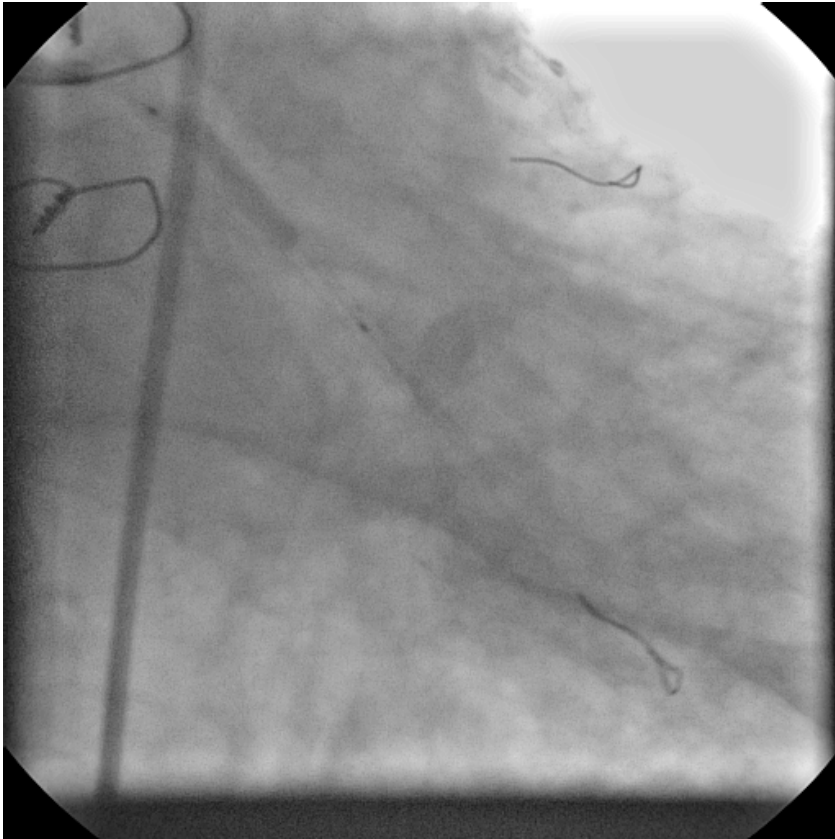

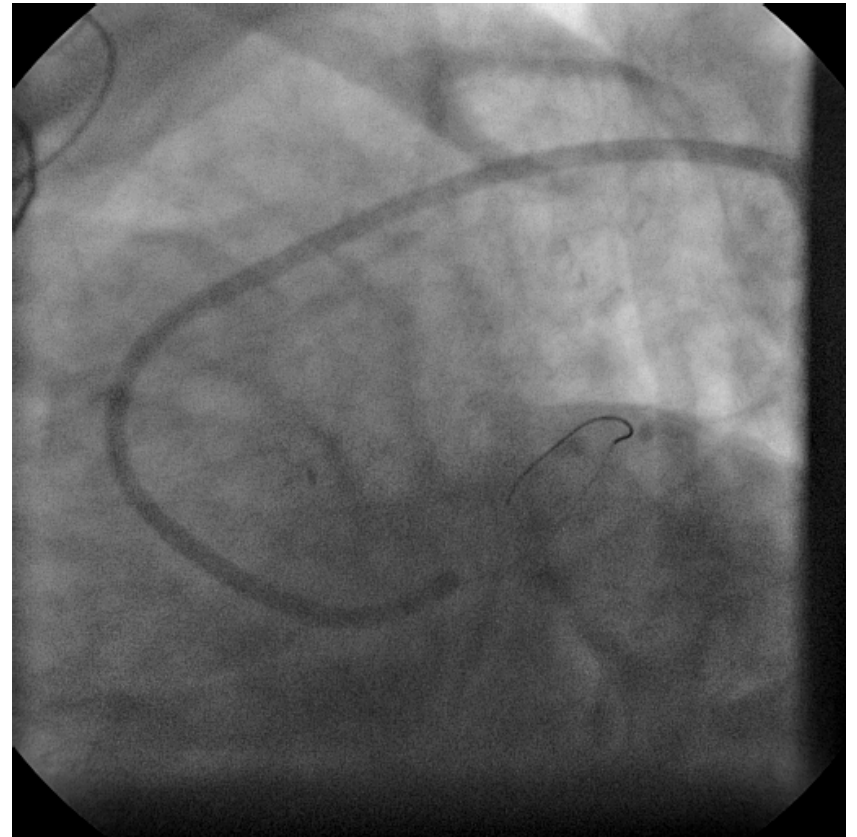

Olgu Sunumu

